

No Vertical Scar Breast Reduction – Modified Passot Technique

Arno R. Schleich MD

Characteristics

- Scar around areola and in fold under breast
- Inferior pedicle type technique
- High reliability regarding lactation, sensation
- Internal shaping with permanent sutures
- Projection difficult to achieve compared to vertical techniques
- Advantageous in dark skinned patients, long breasts, extreme gigantomastia

Example 1



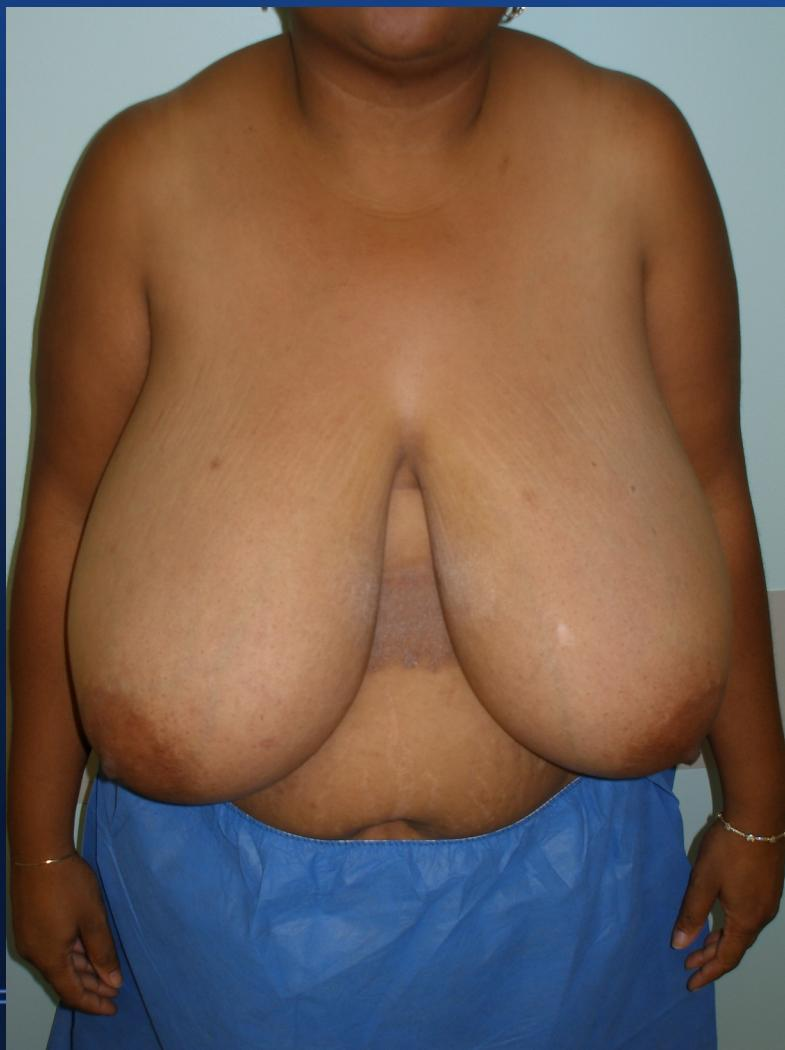

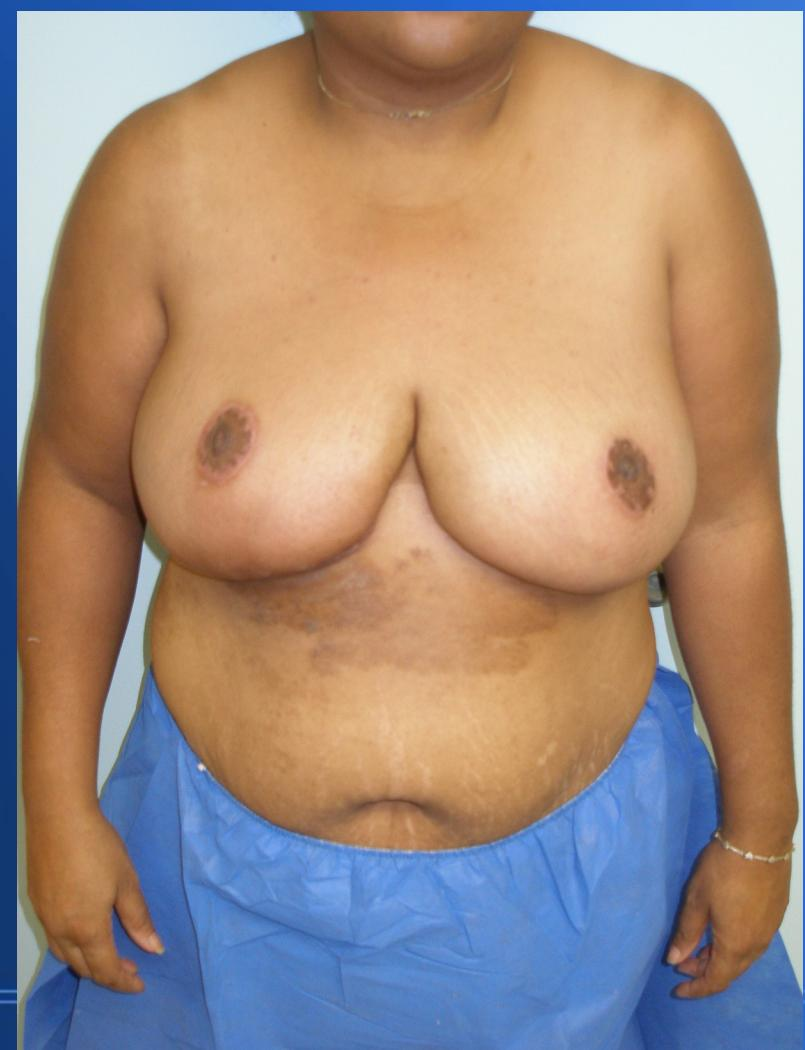

Example 1



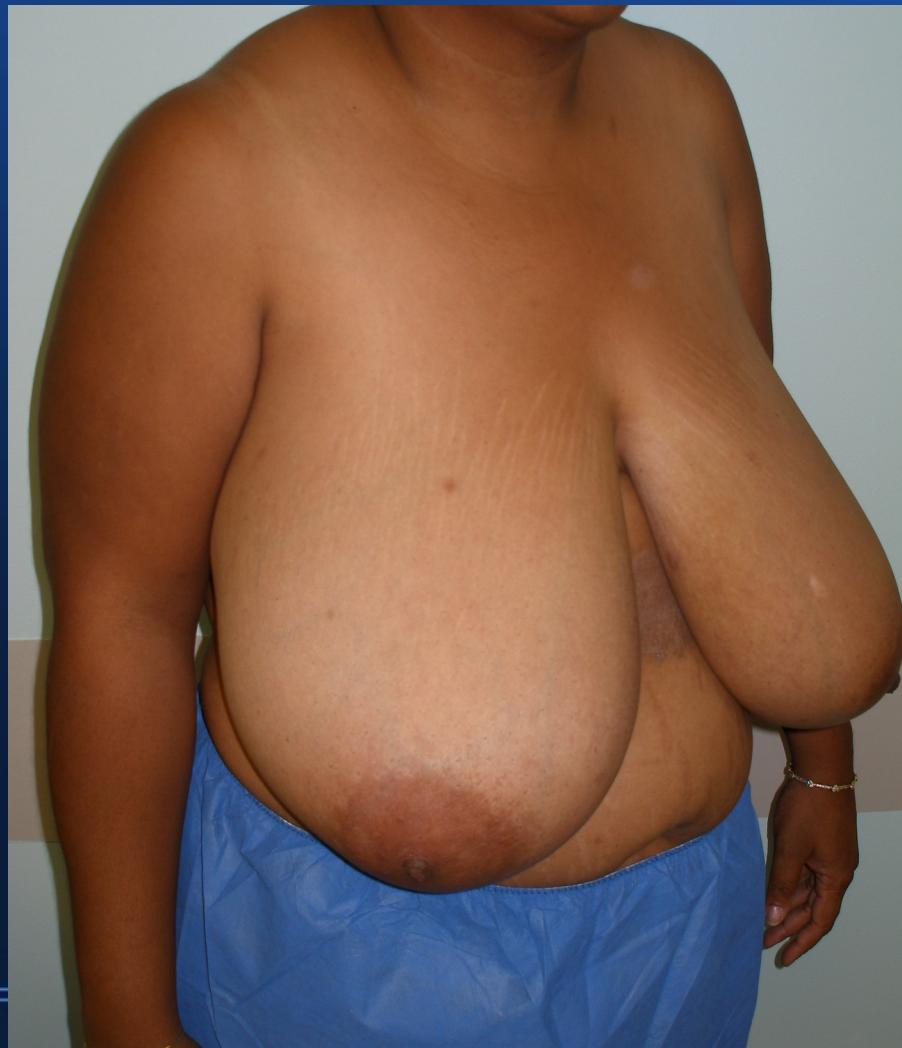

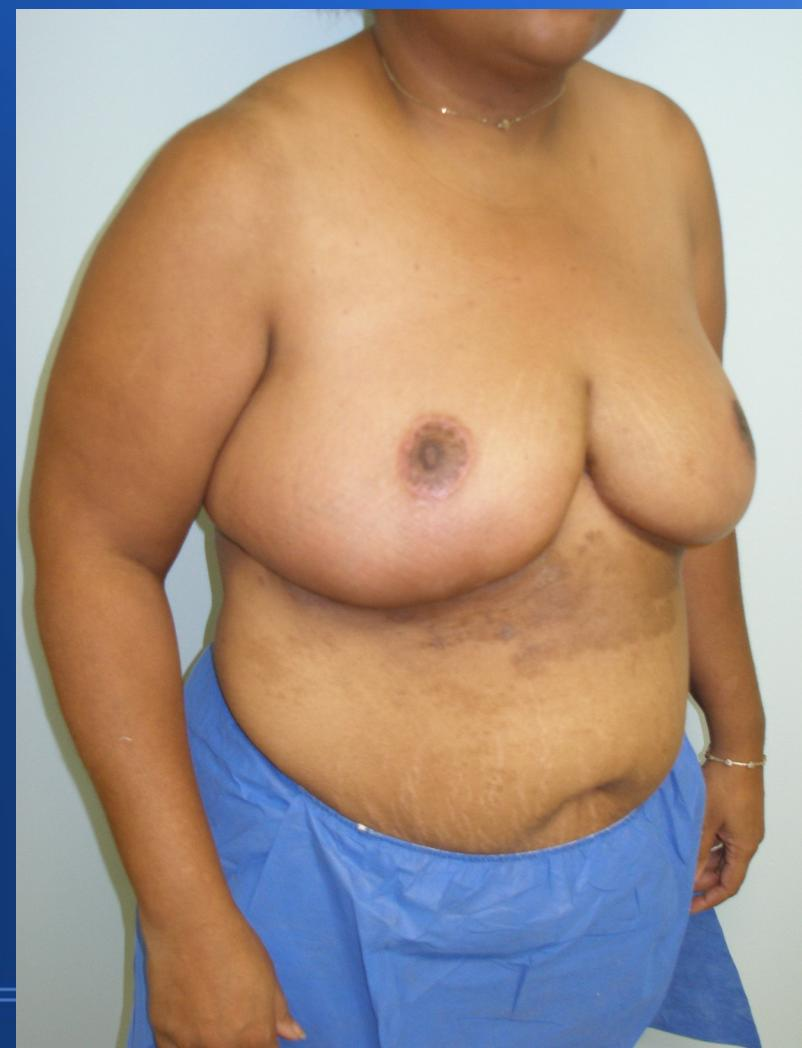

Example 1



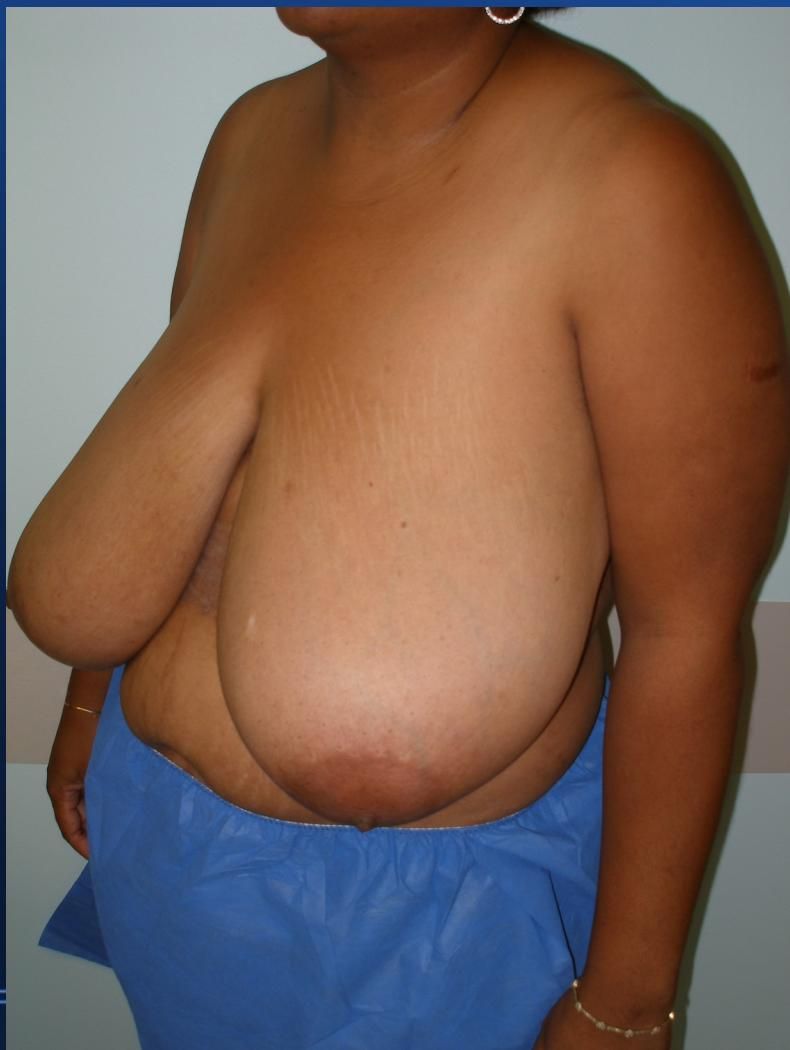

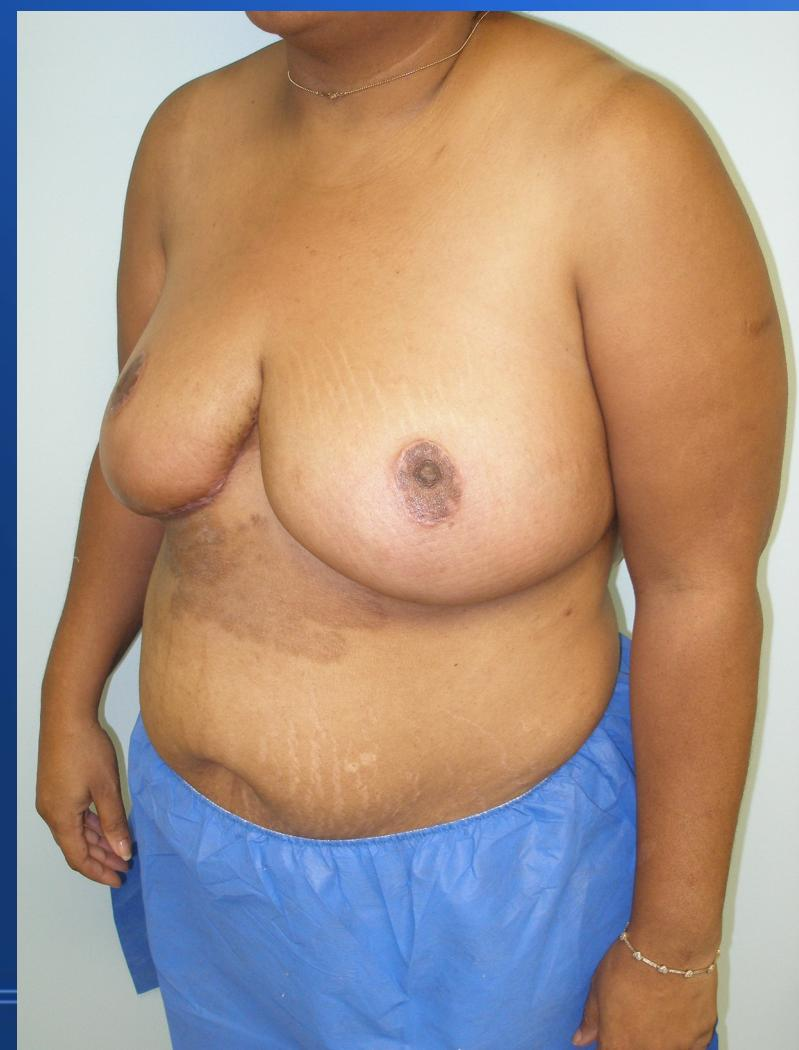

Example 2



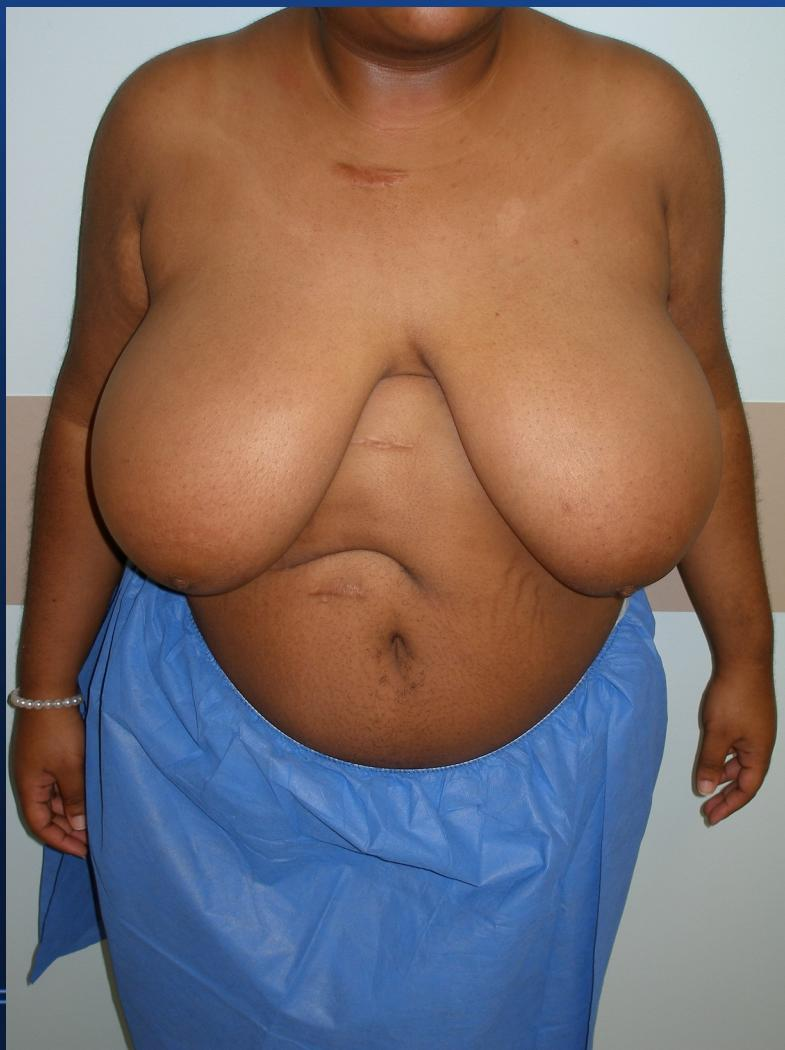

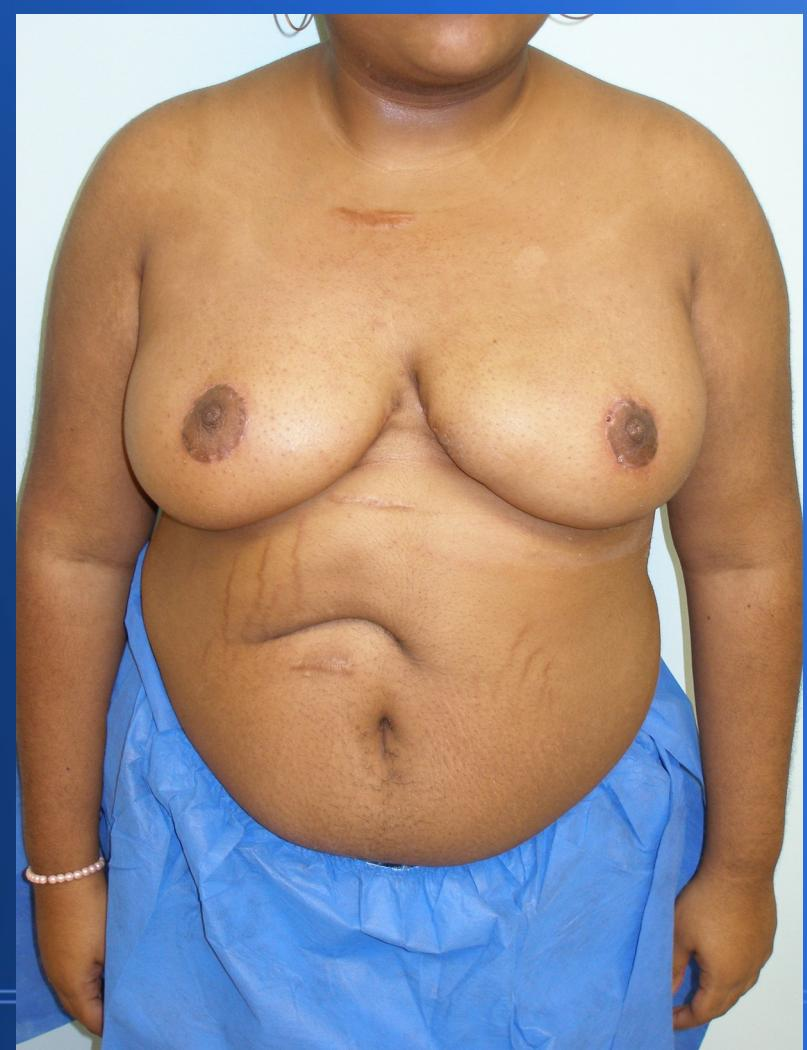

Example 2



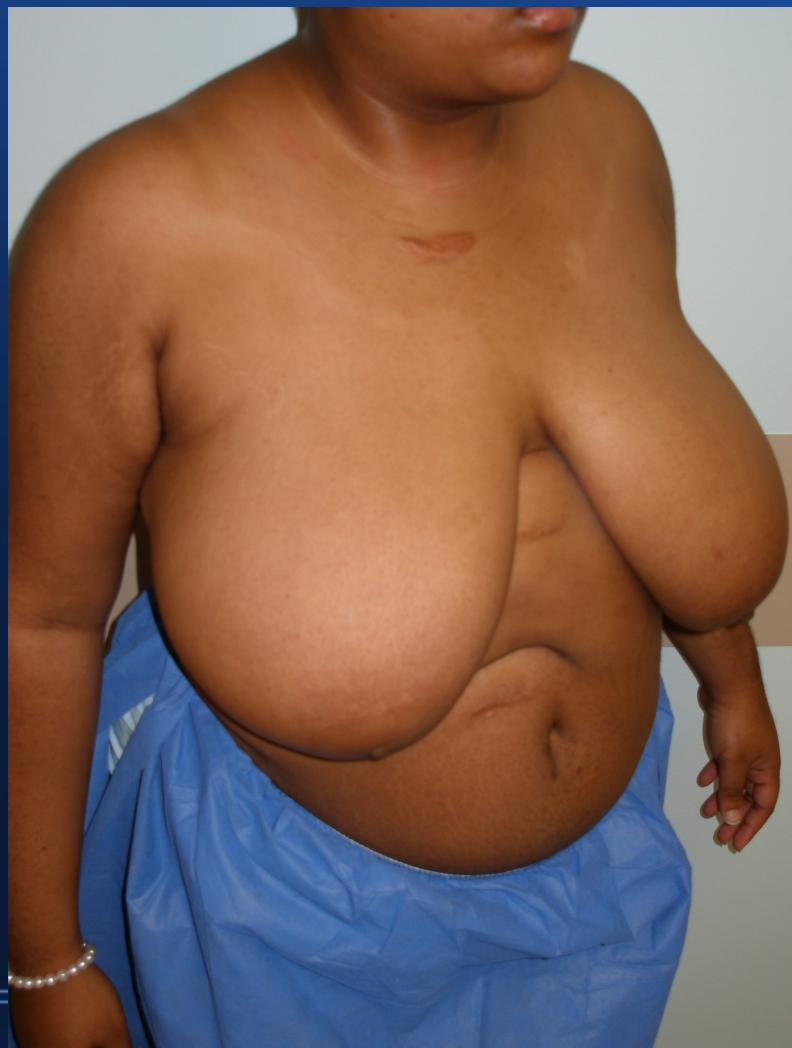

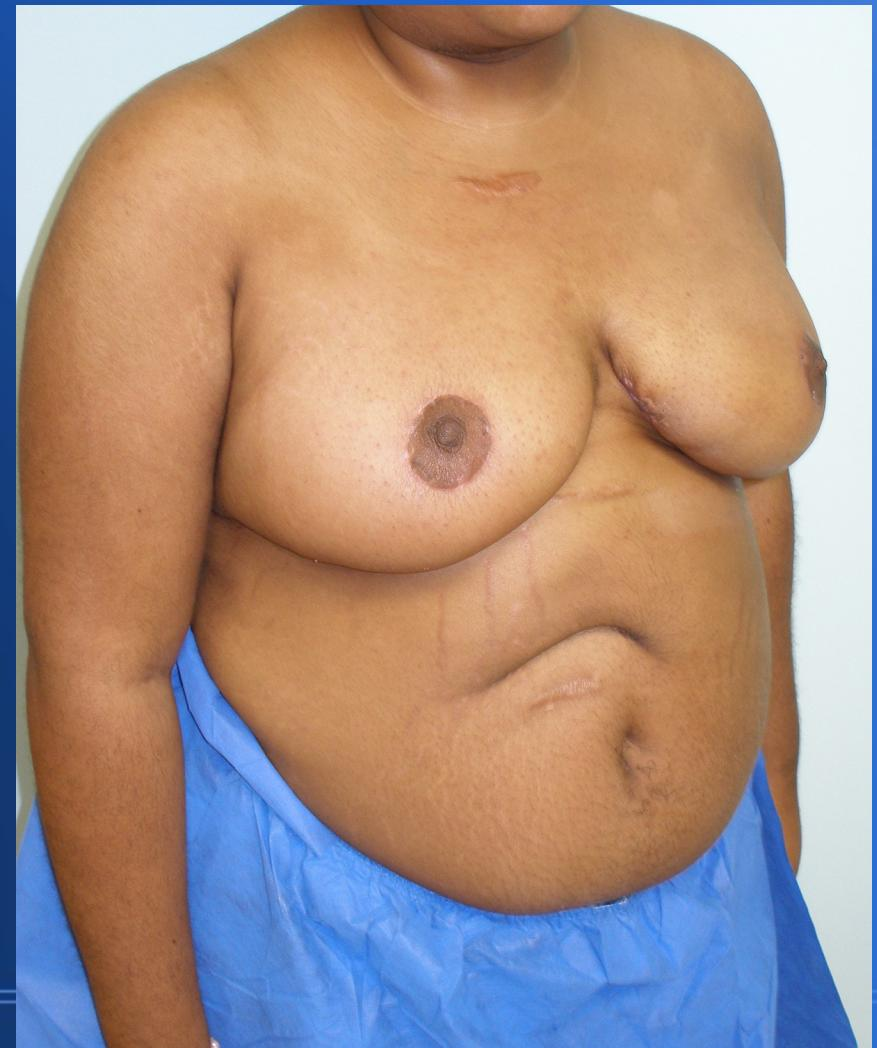

Example 2



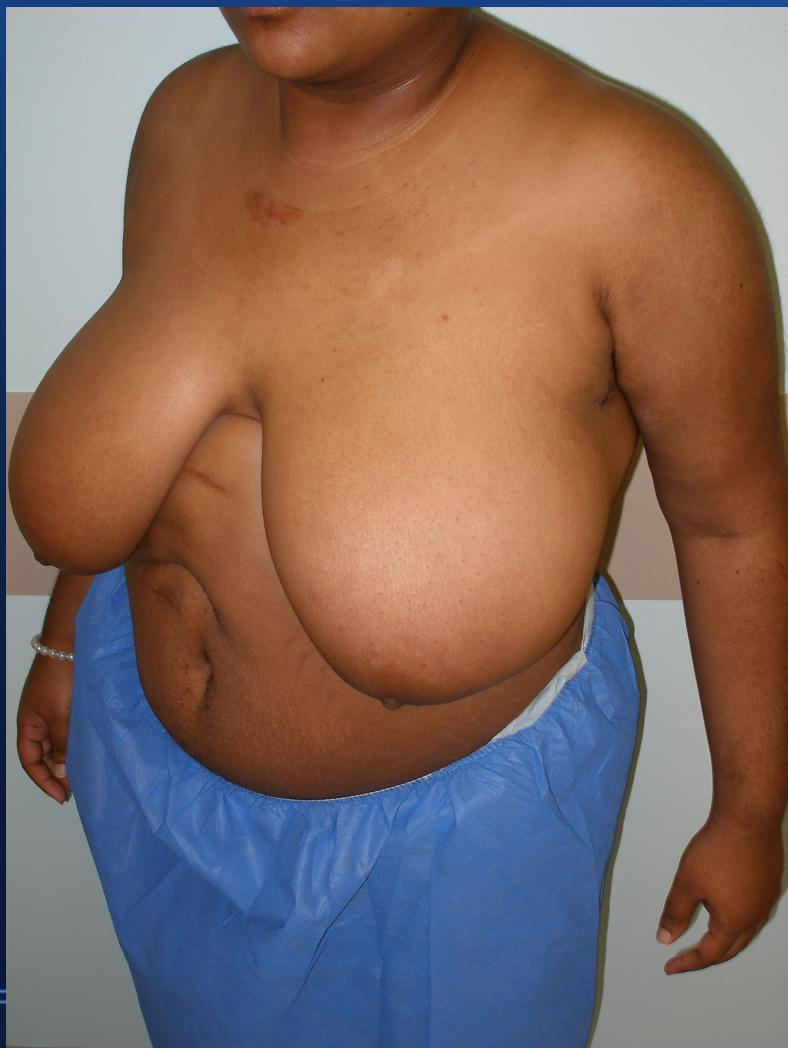

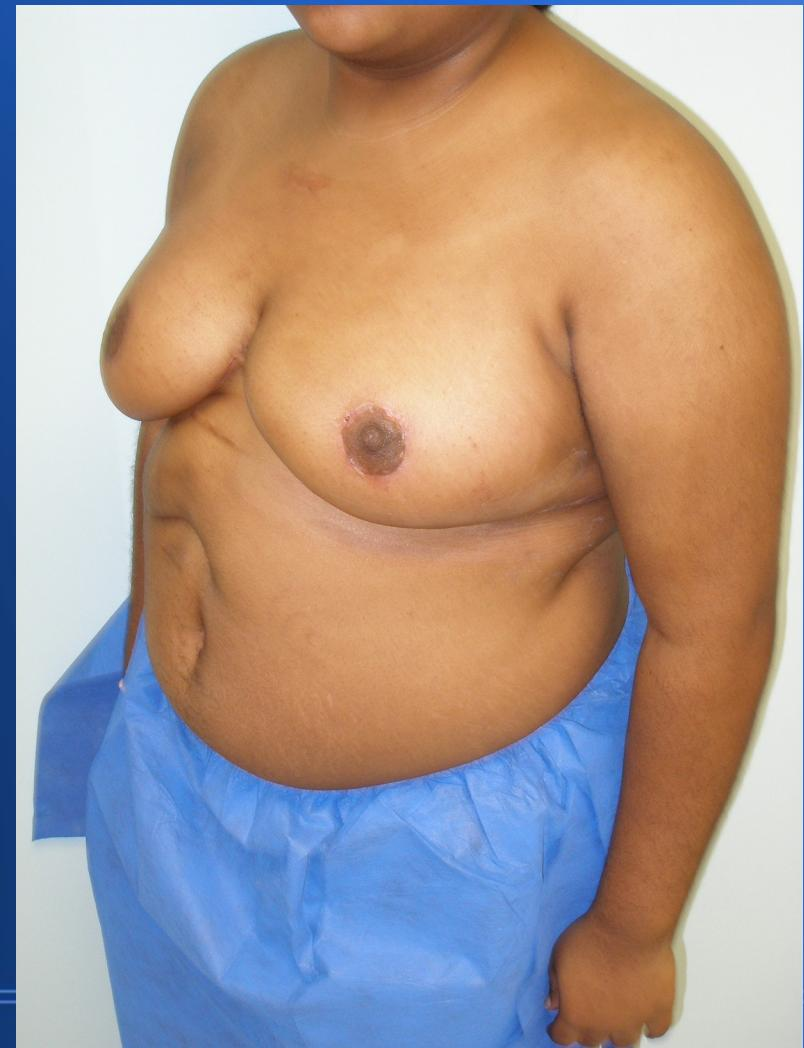

Example 3



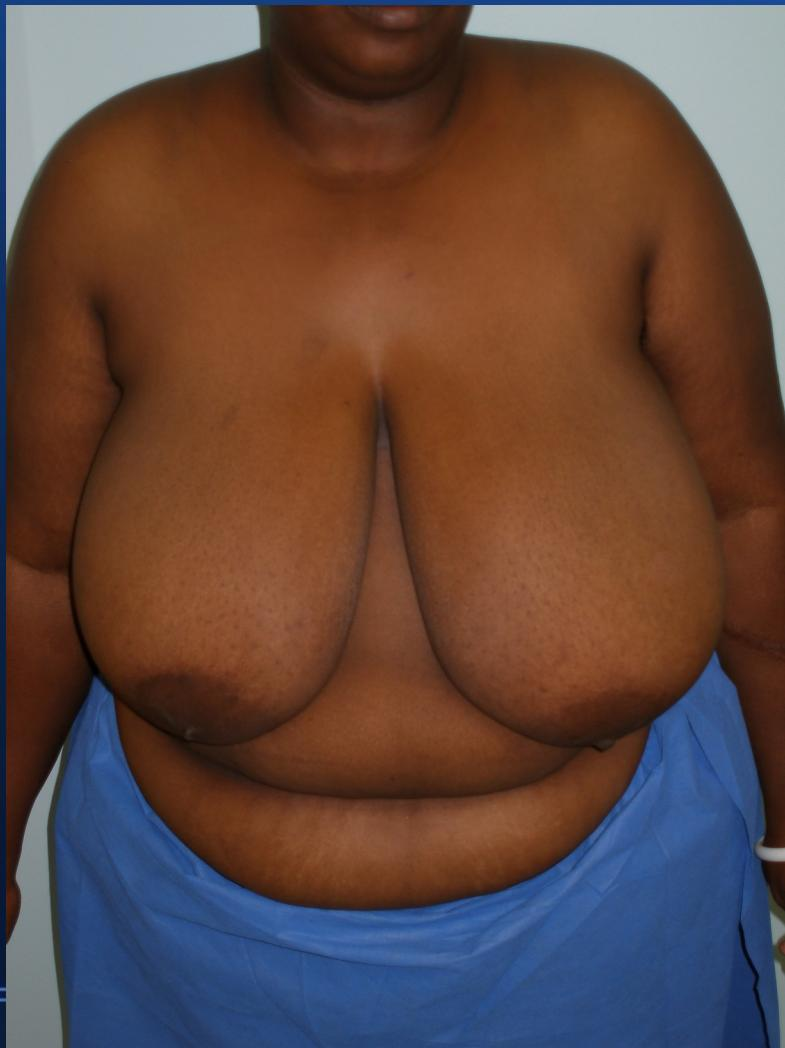

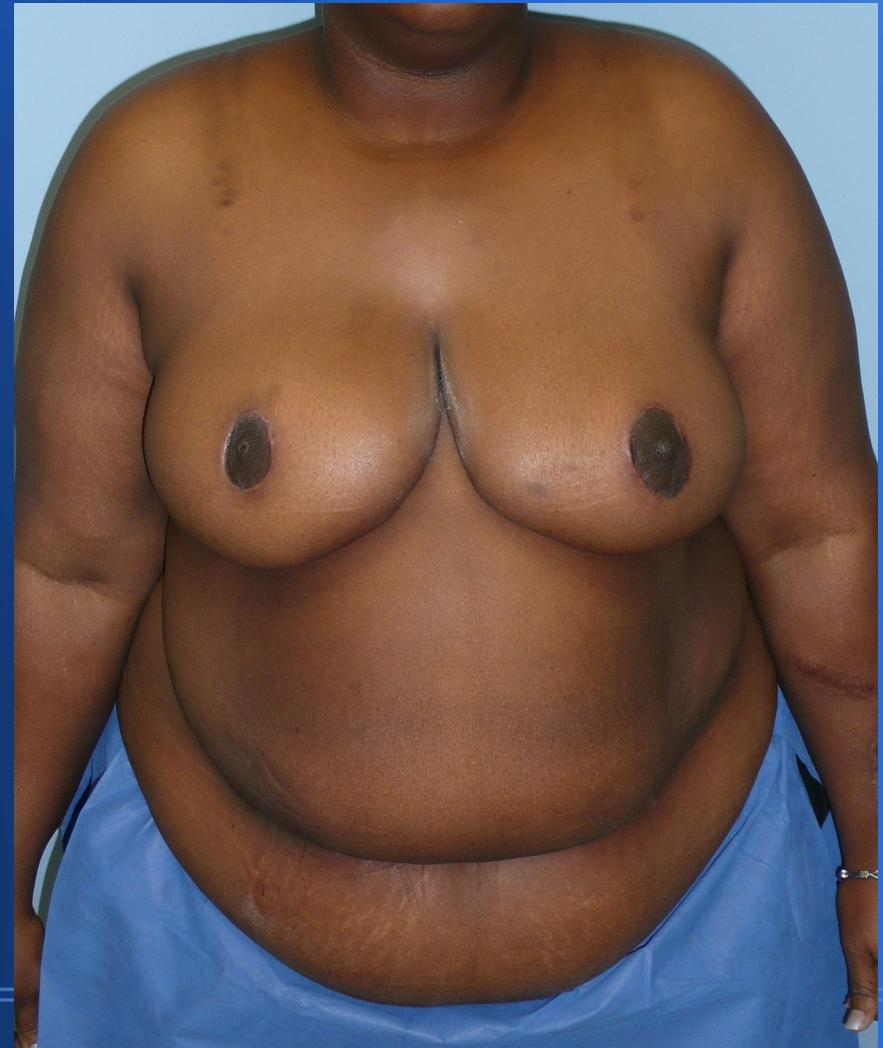

Example 3



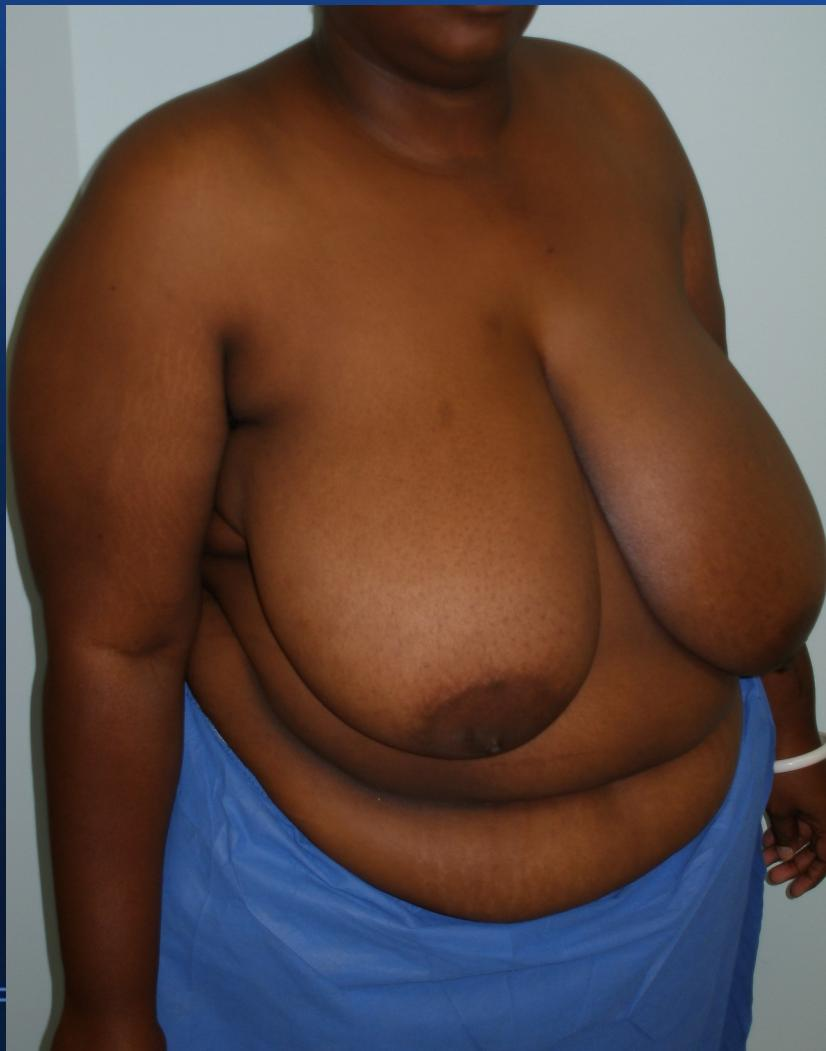

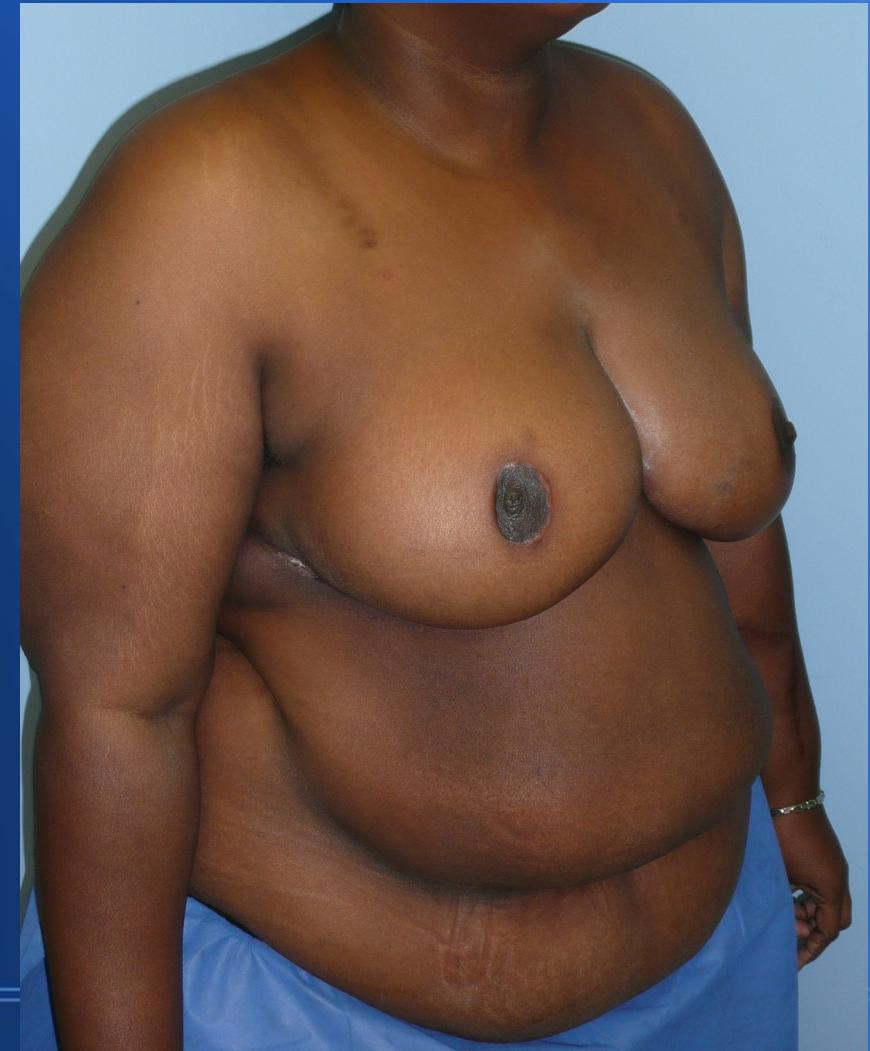

Example 3



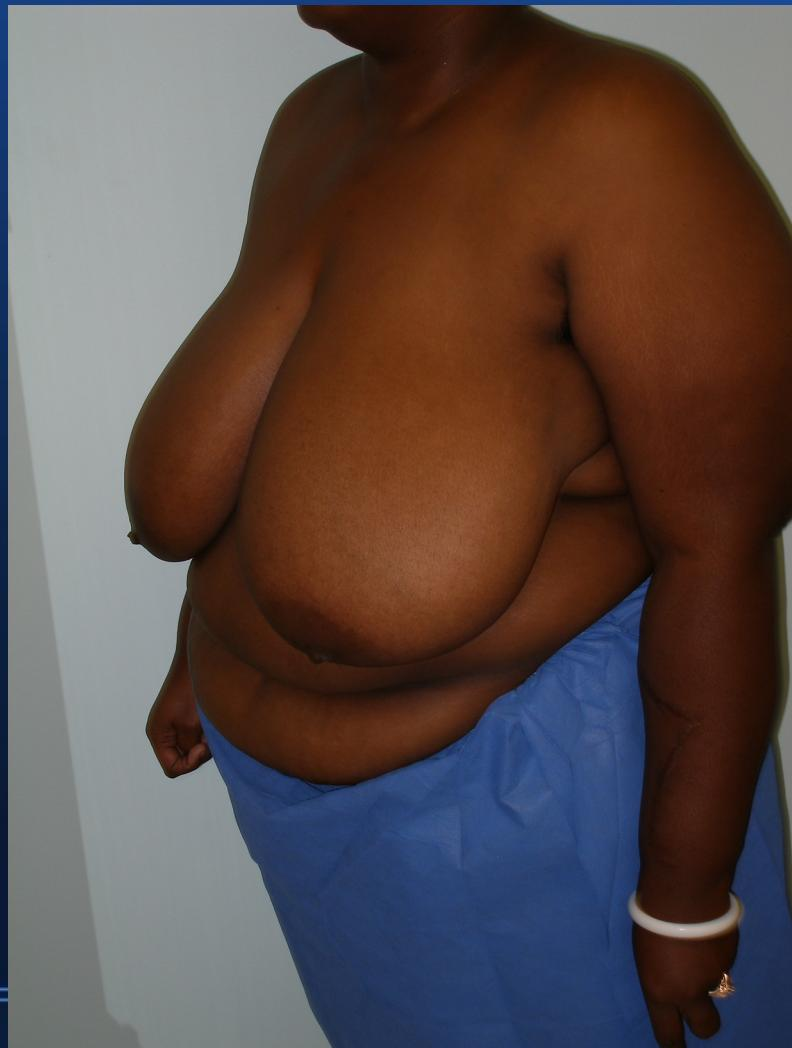

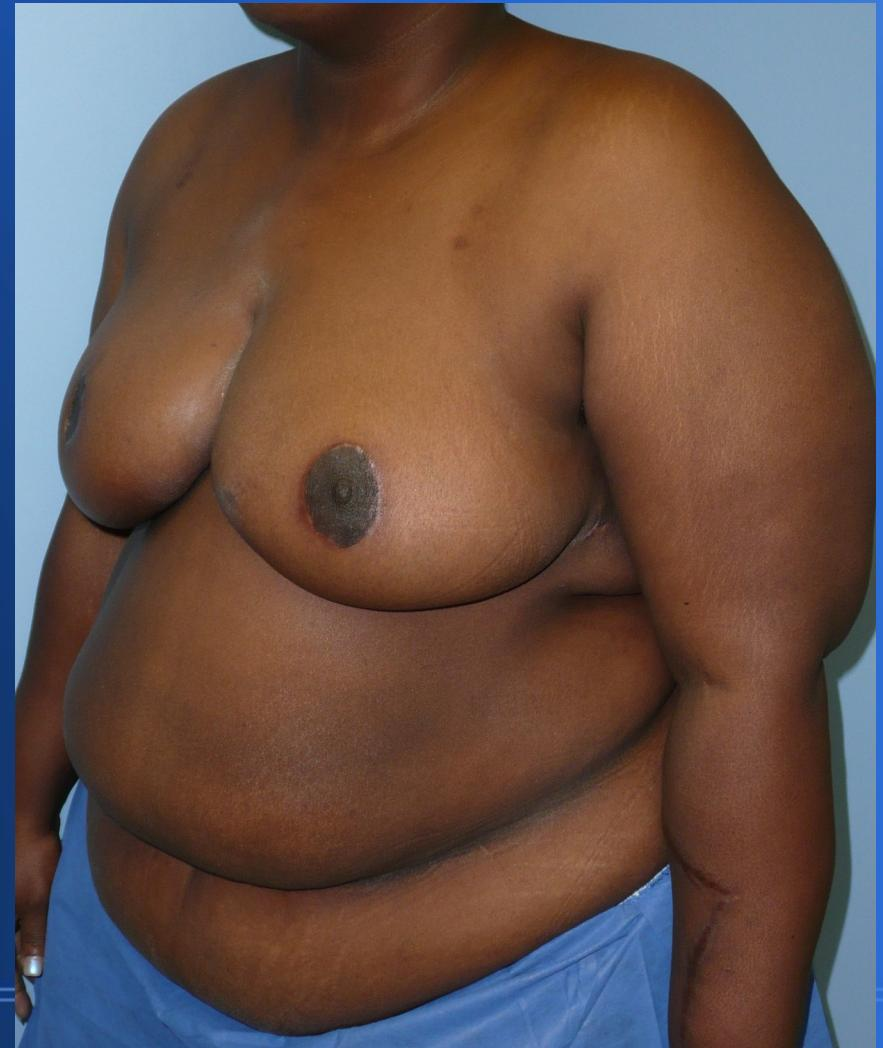

Example 4



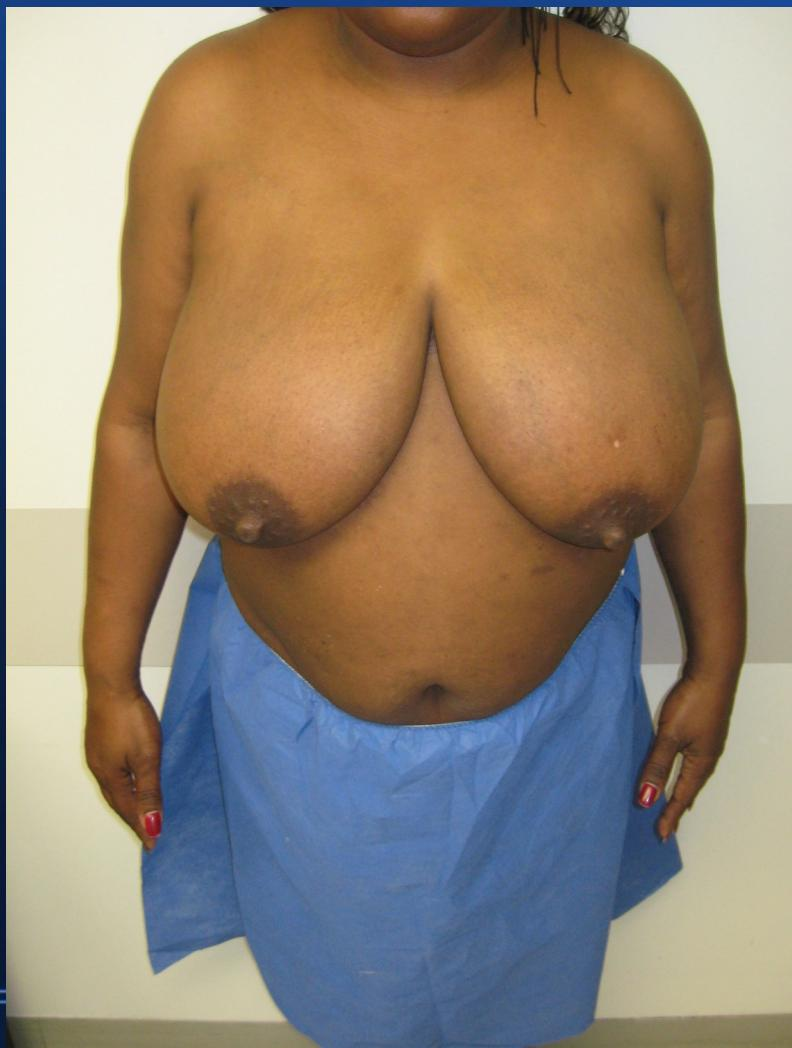

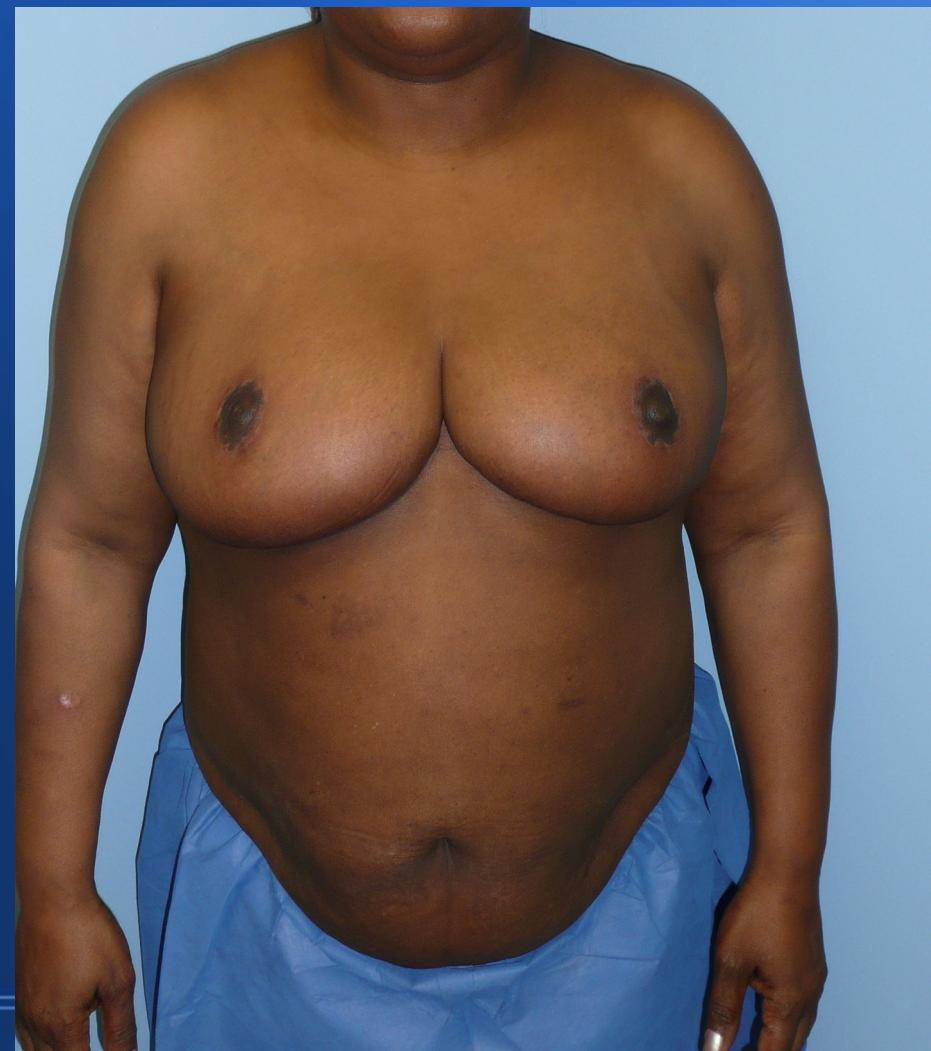

Example 4



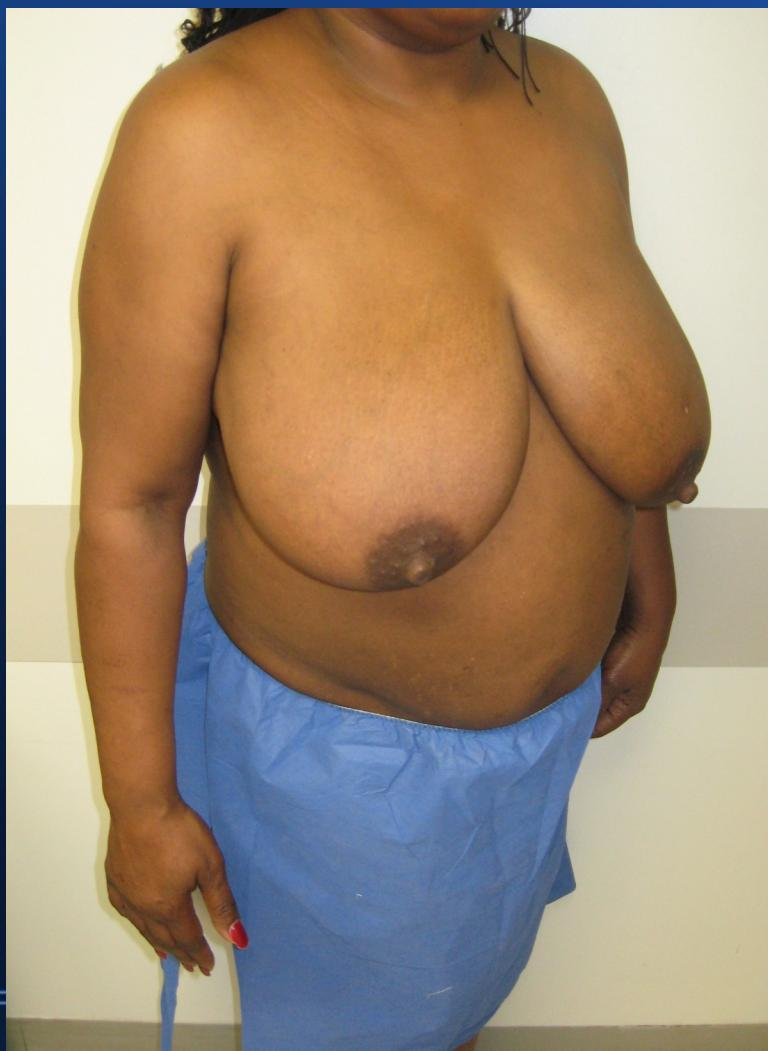

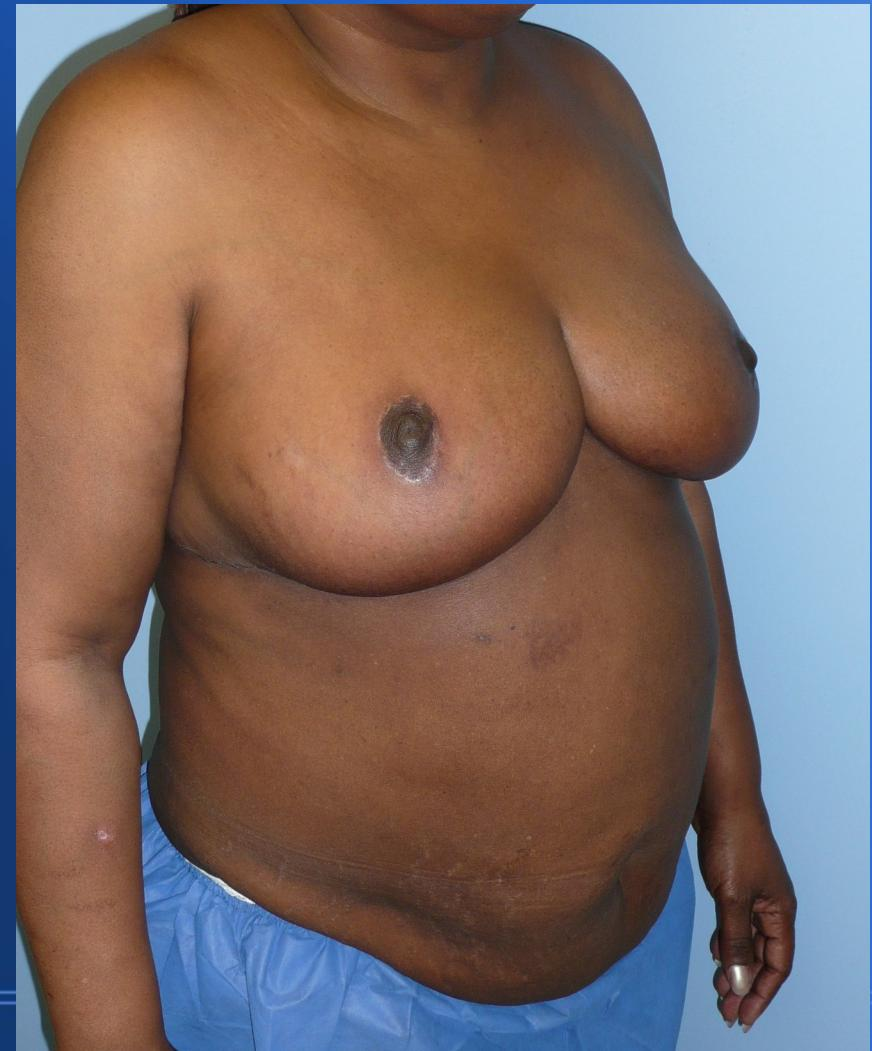

Example 4



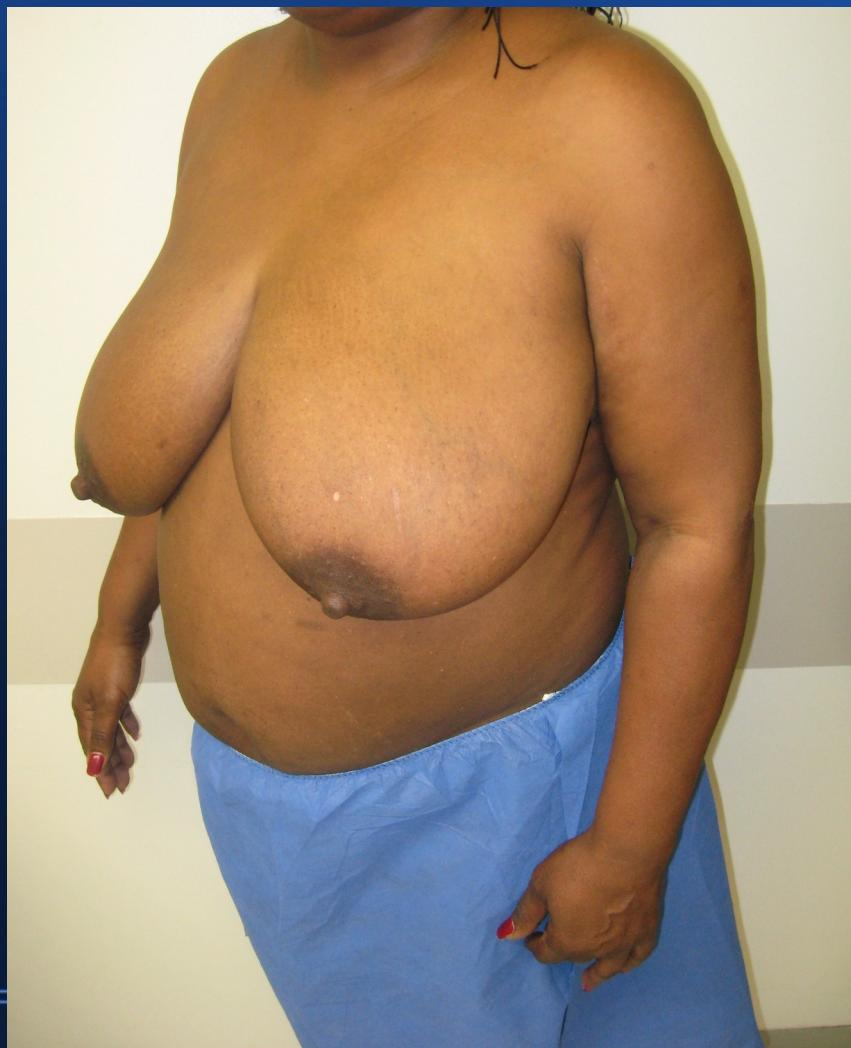

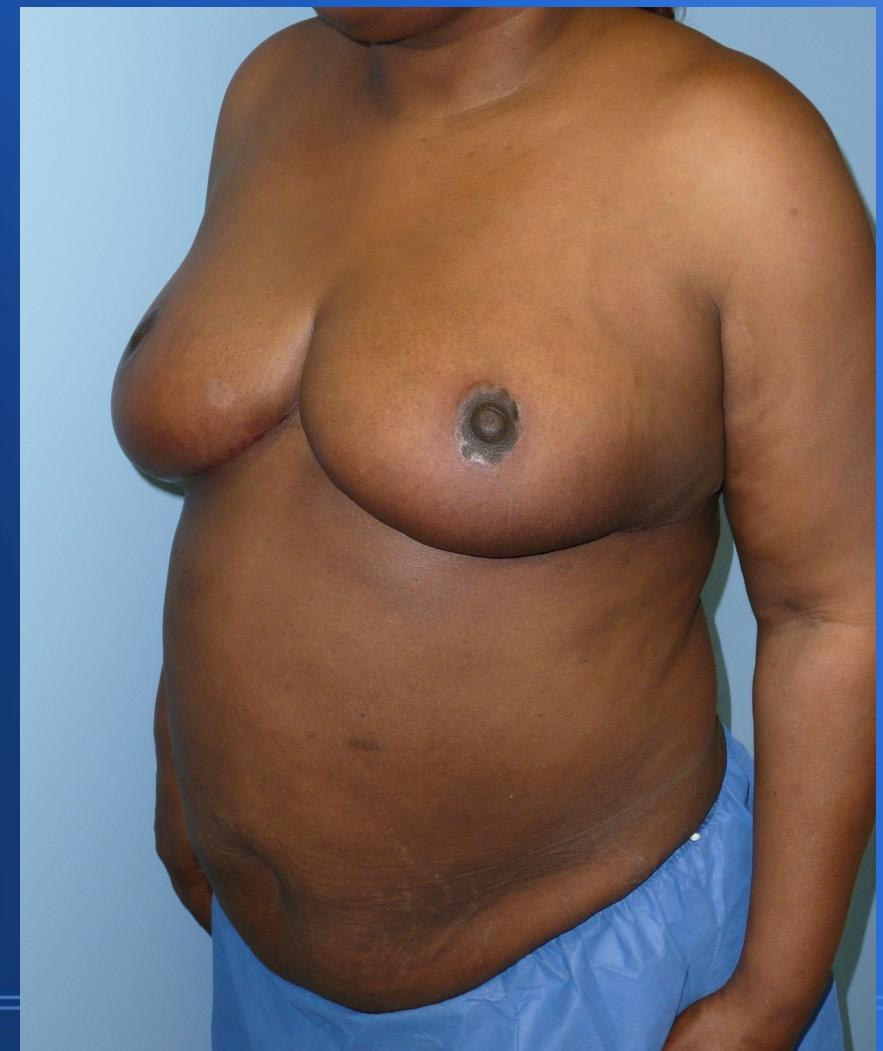

Example 4



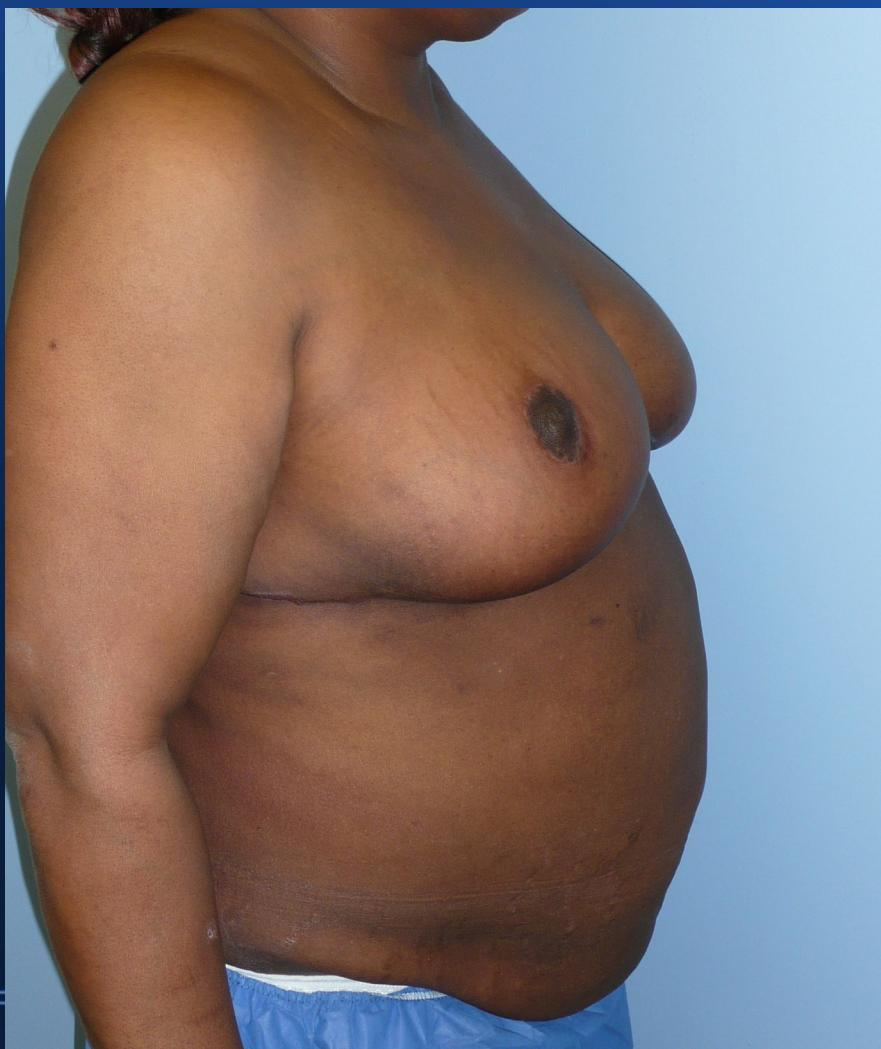

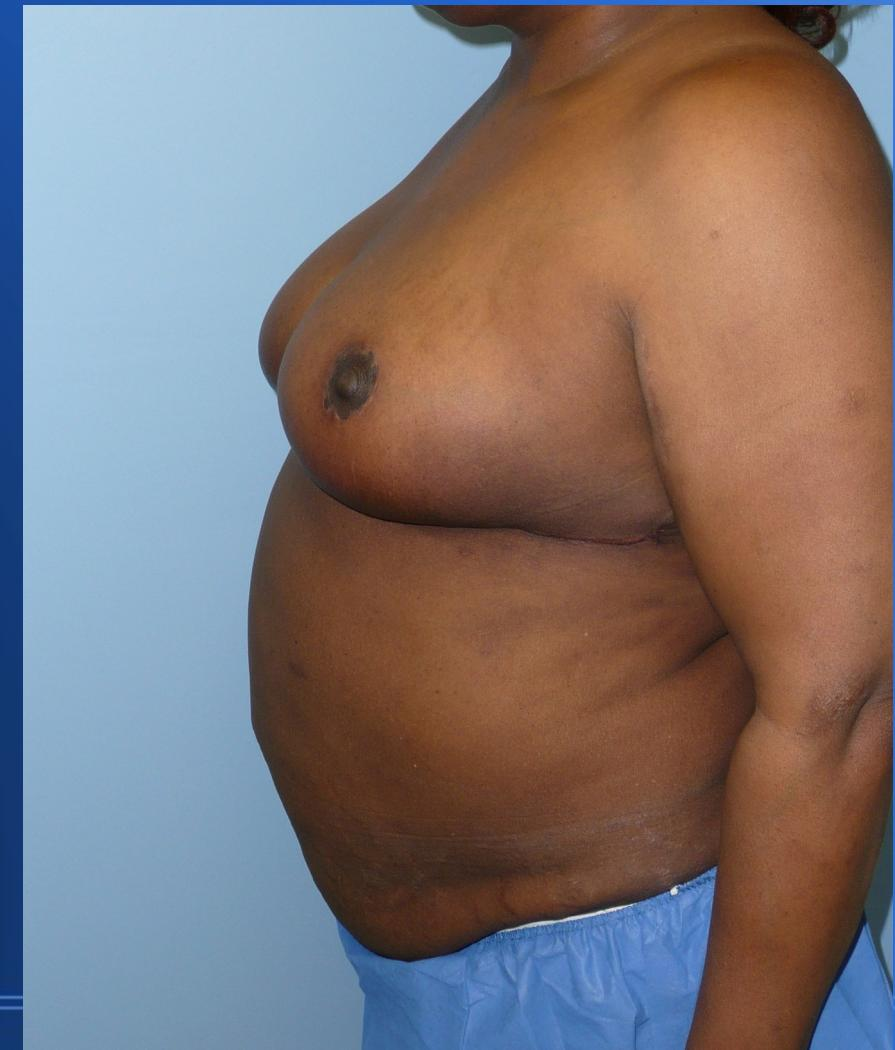

Example 4



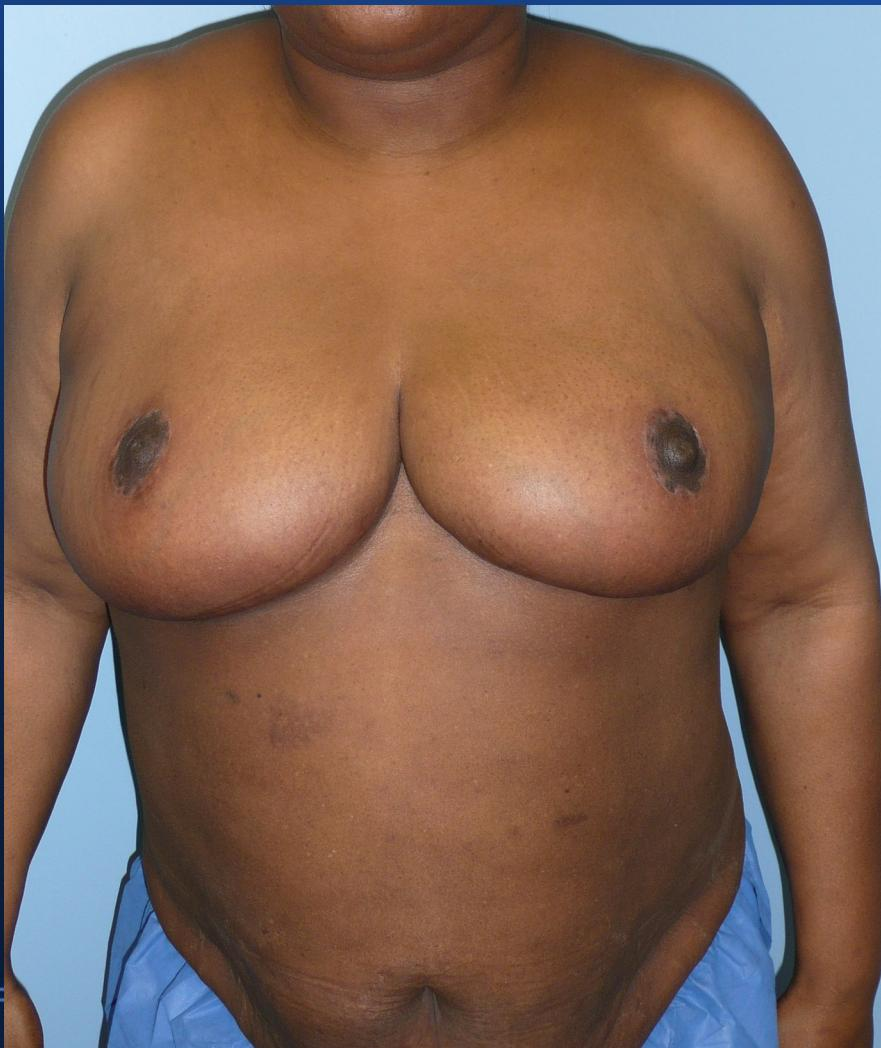

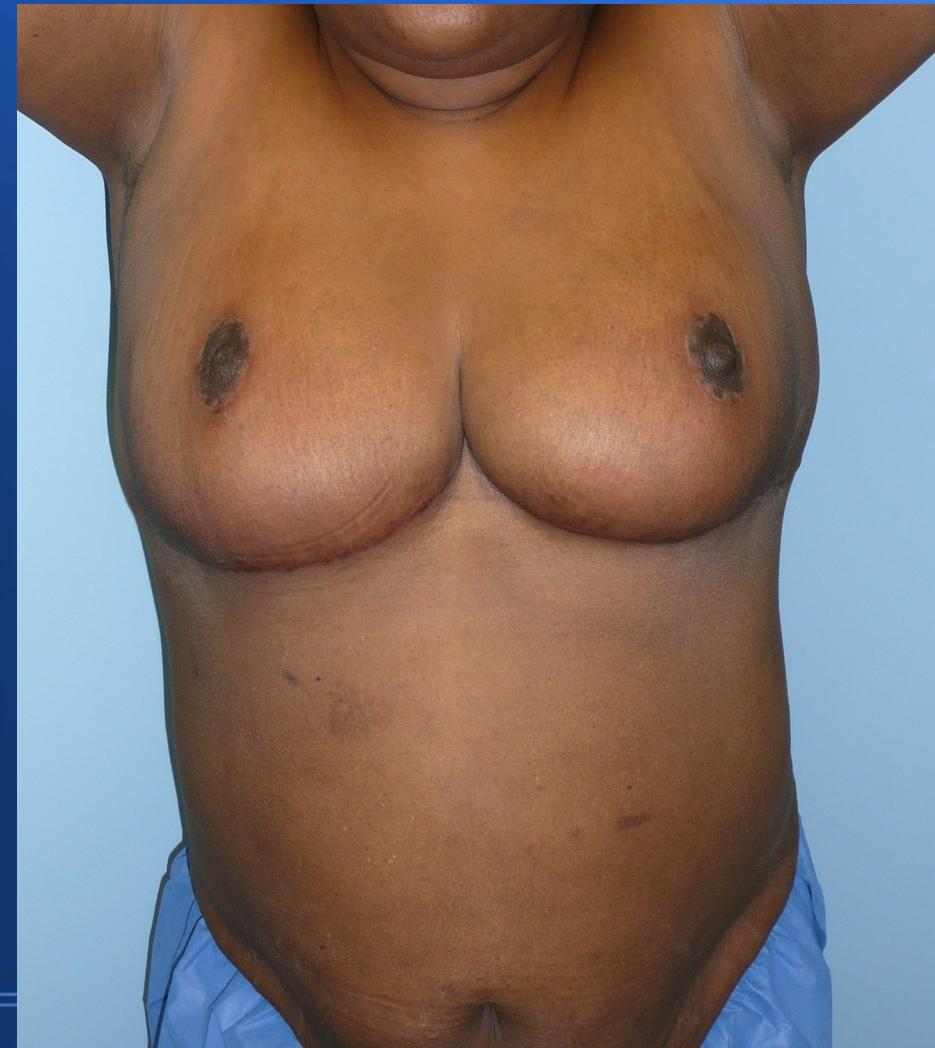

Example 5



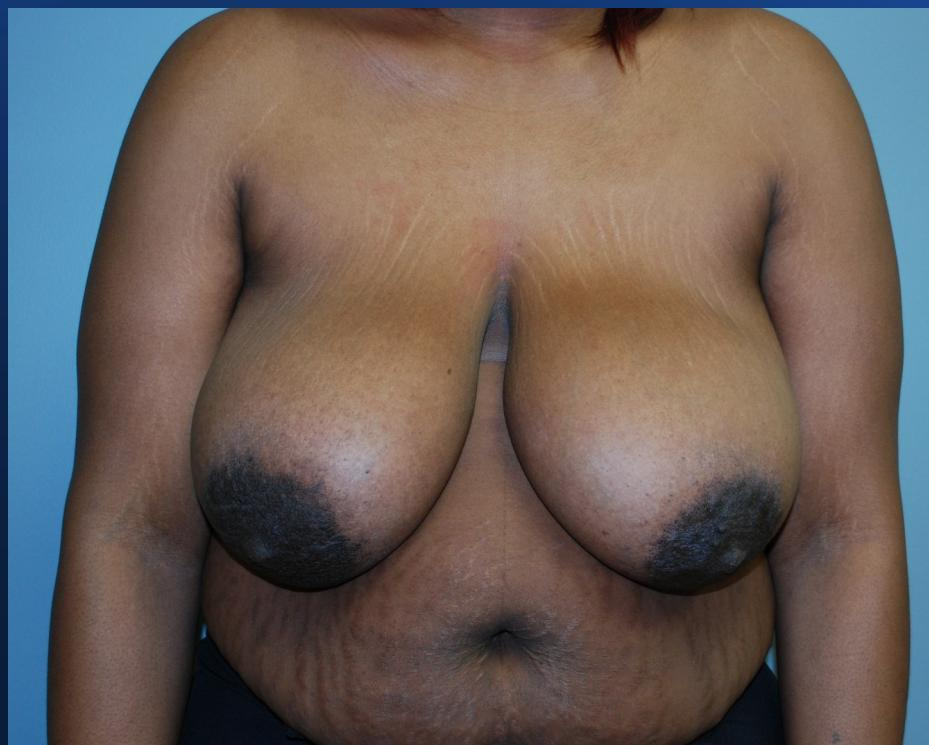

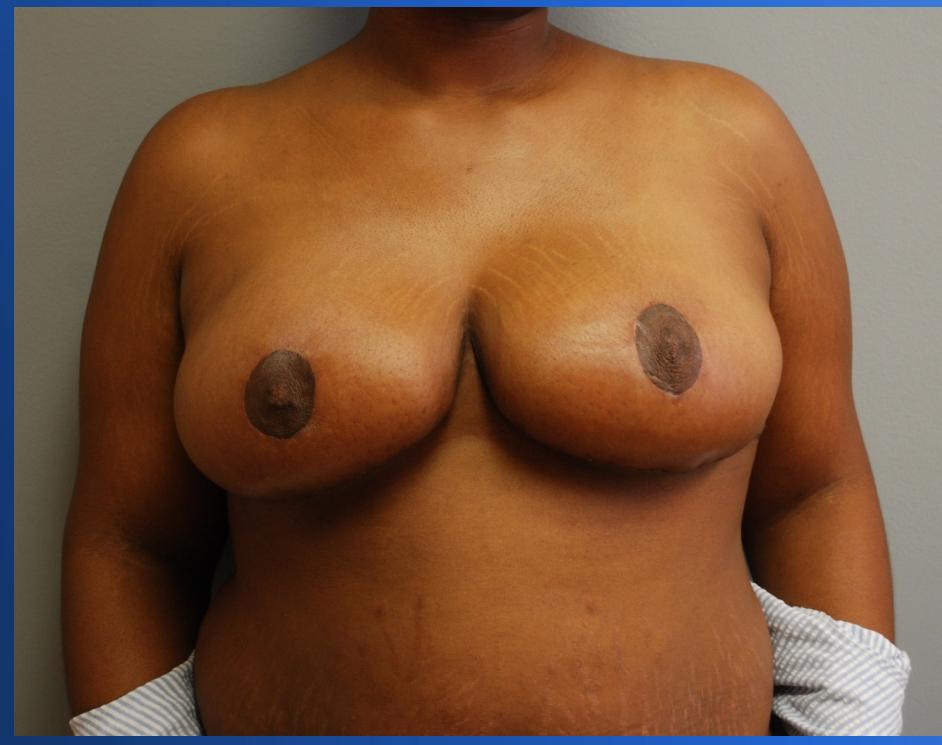

Example 5



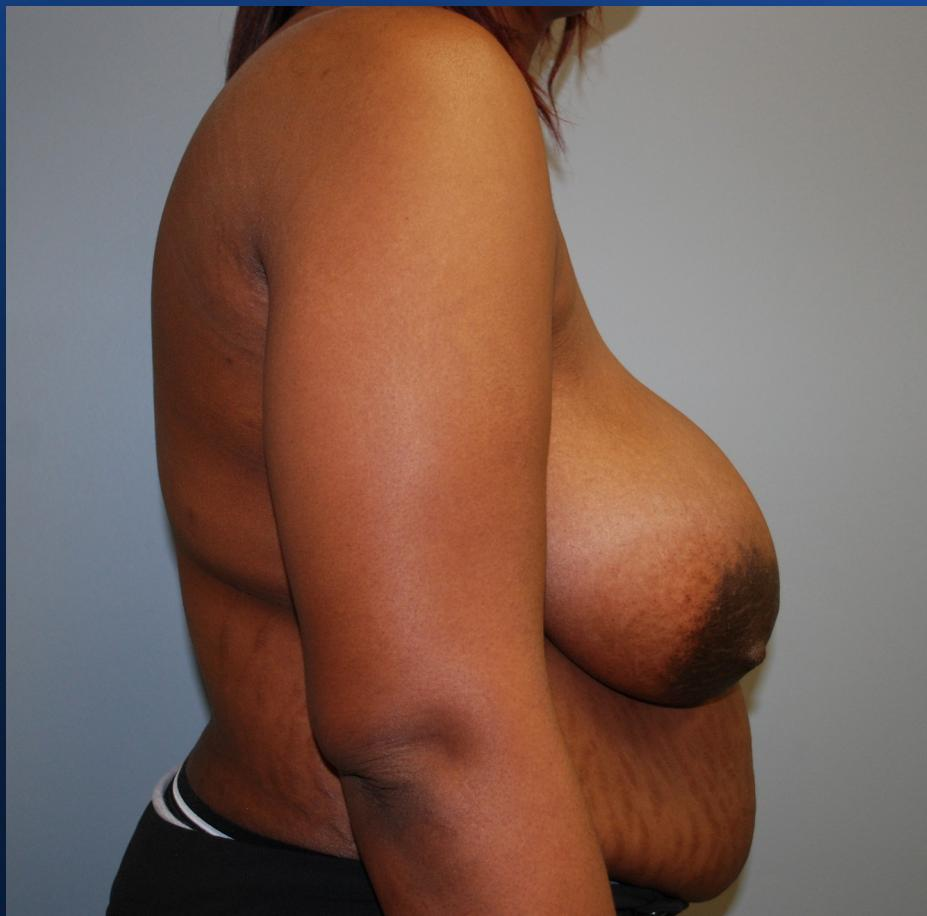

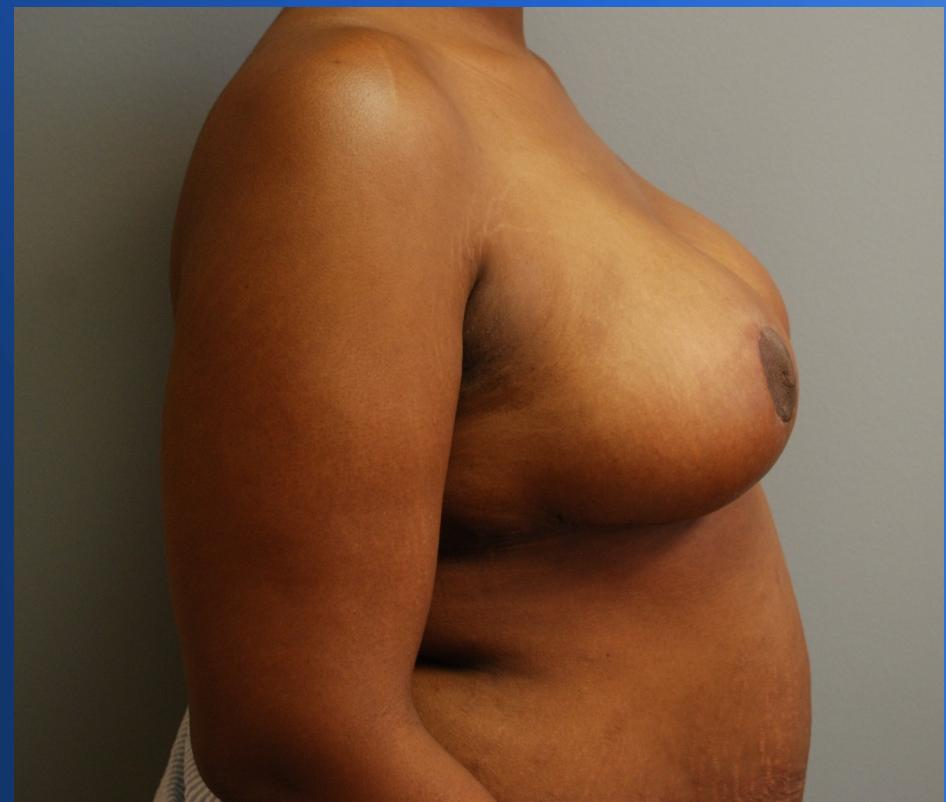

Example 5



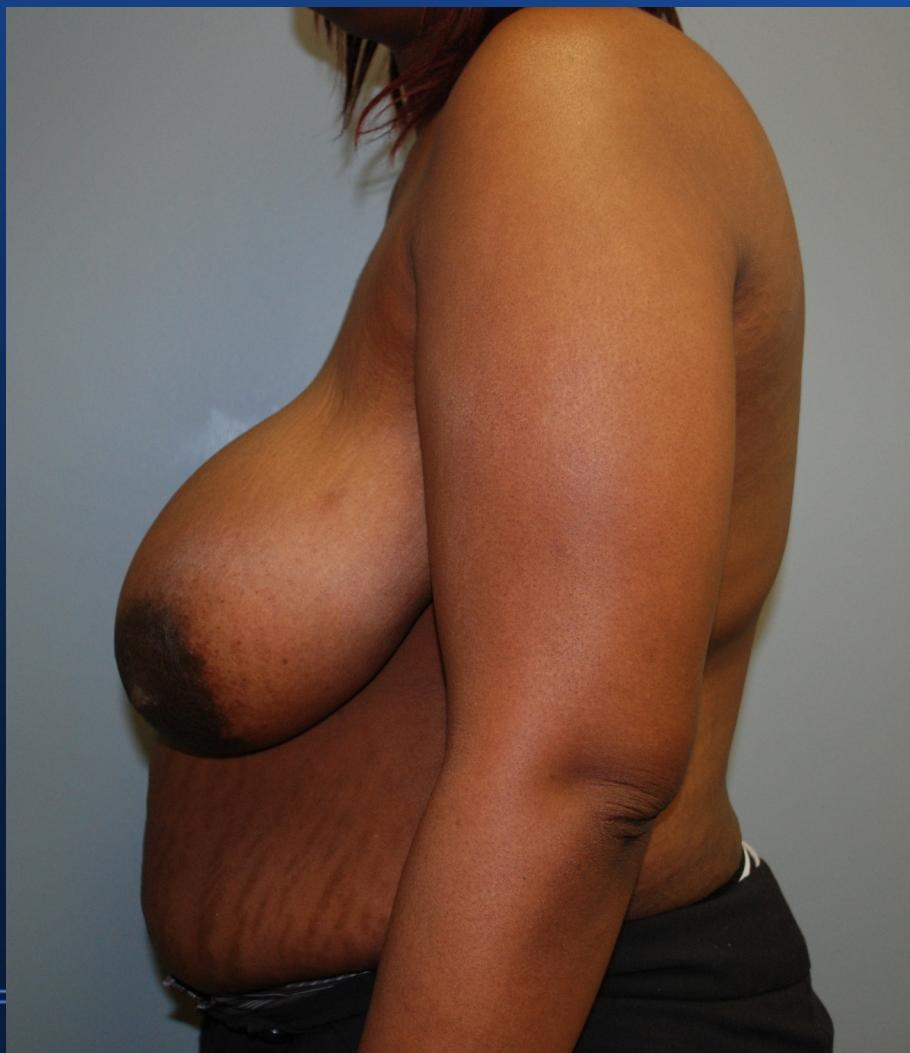

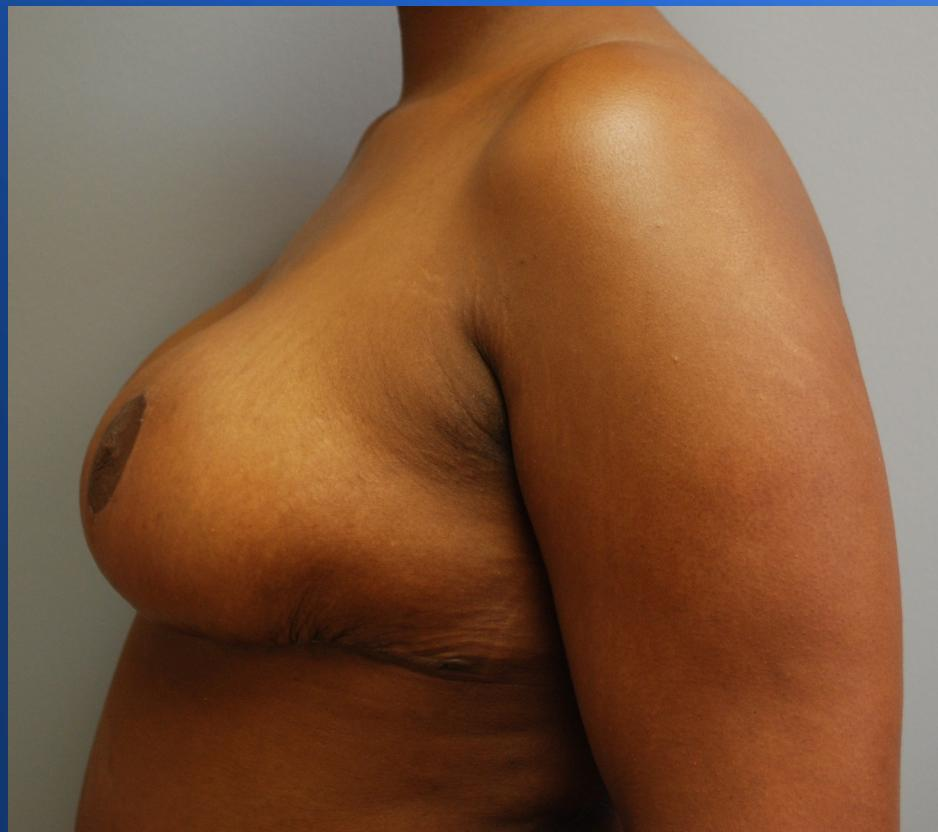

Example 5



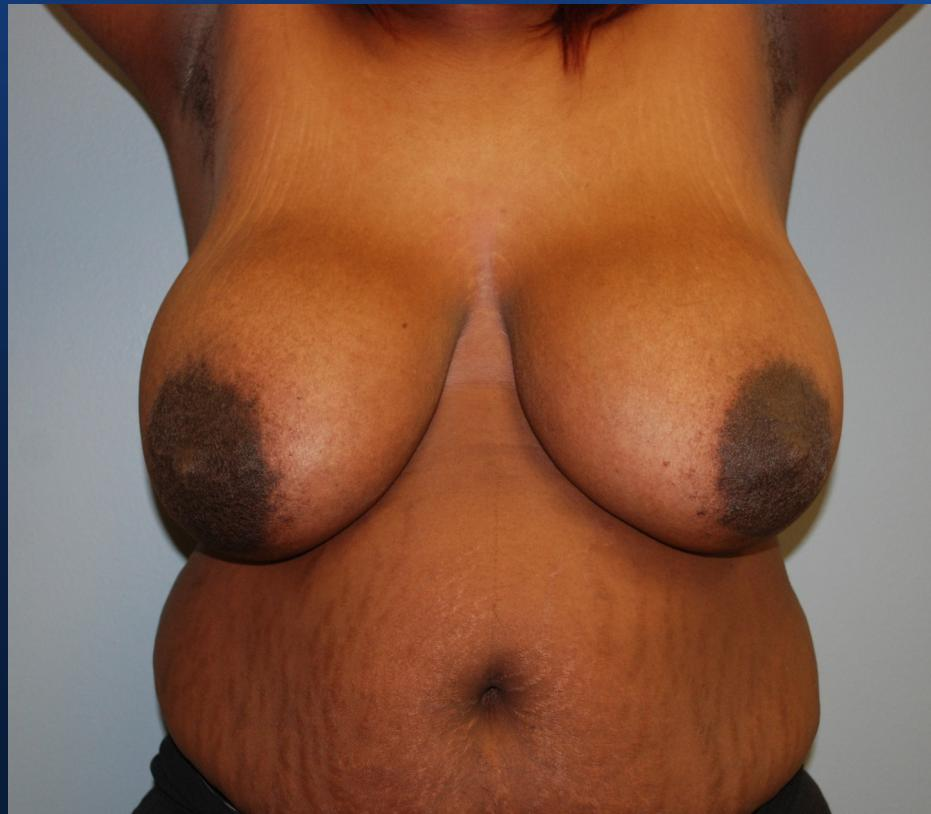

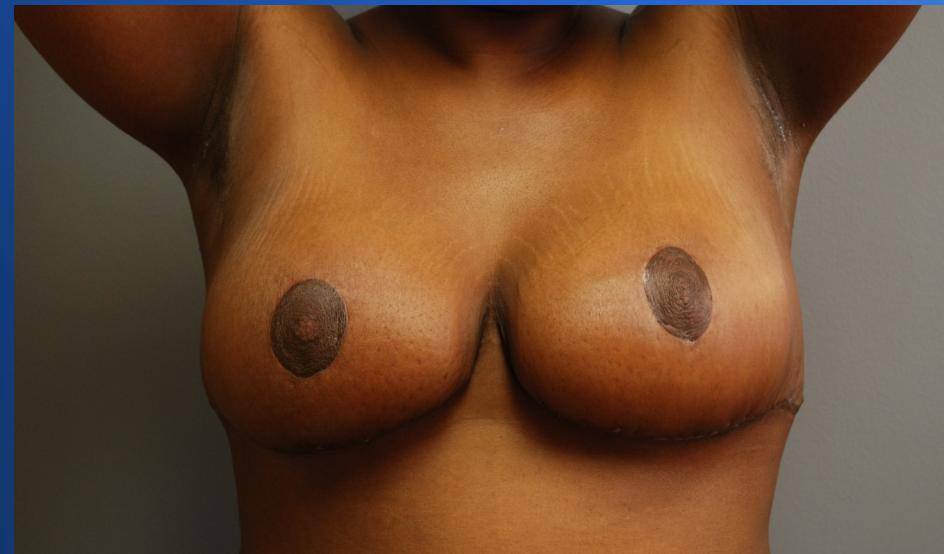

Example 6



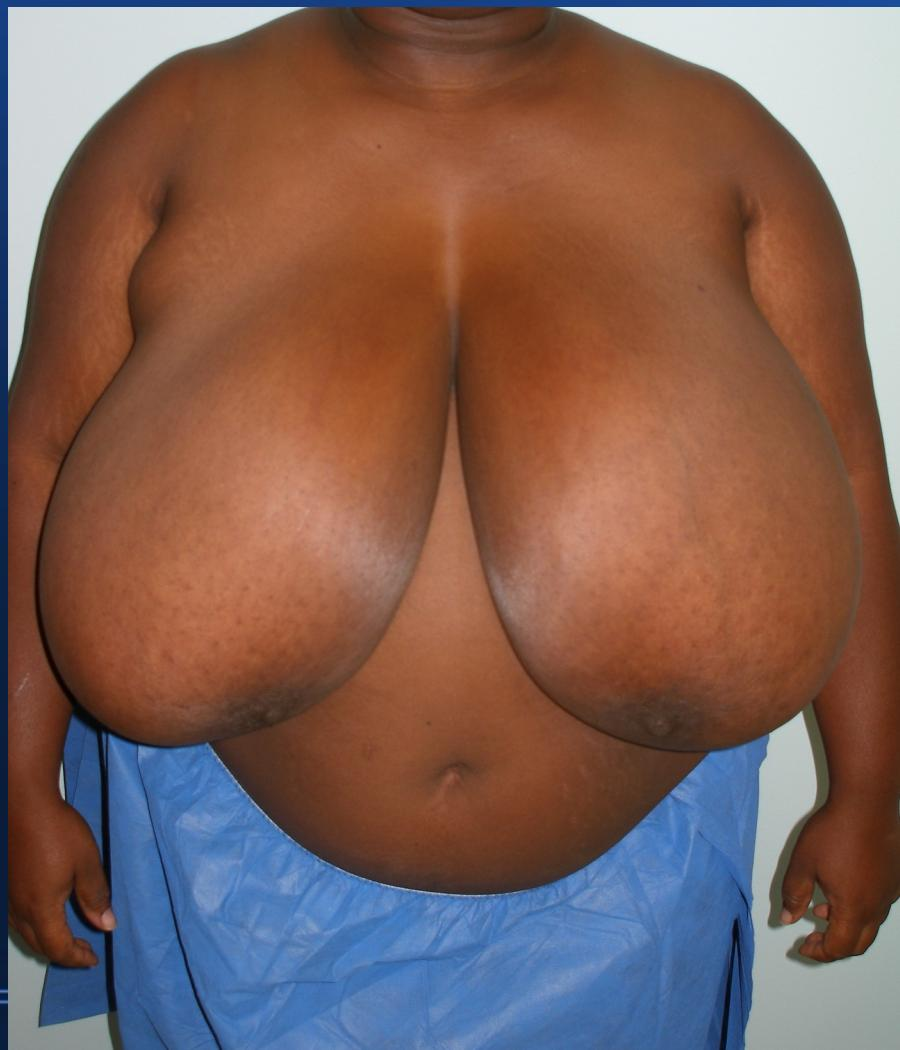

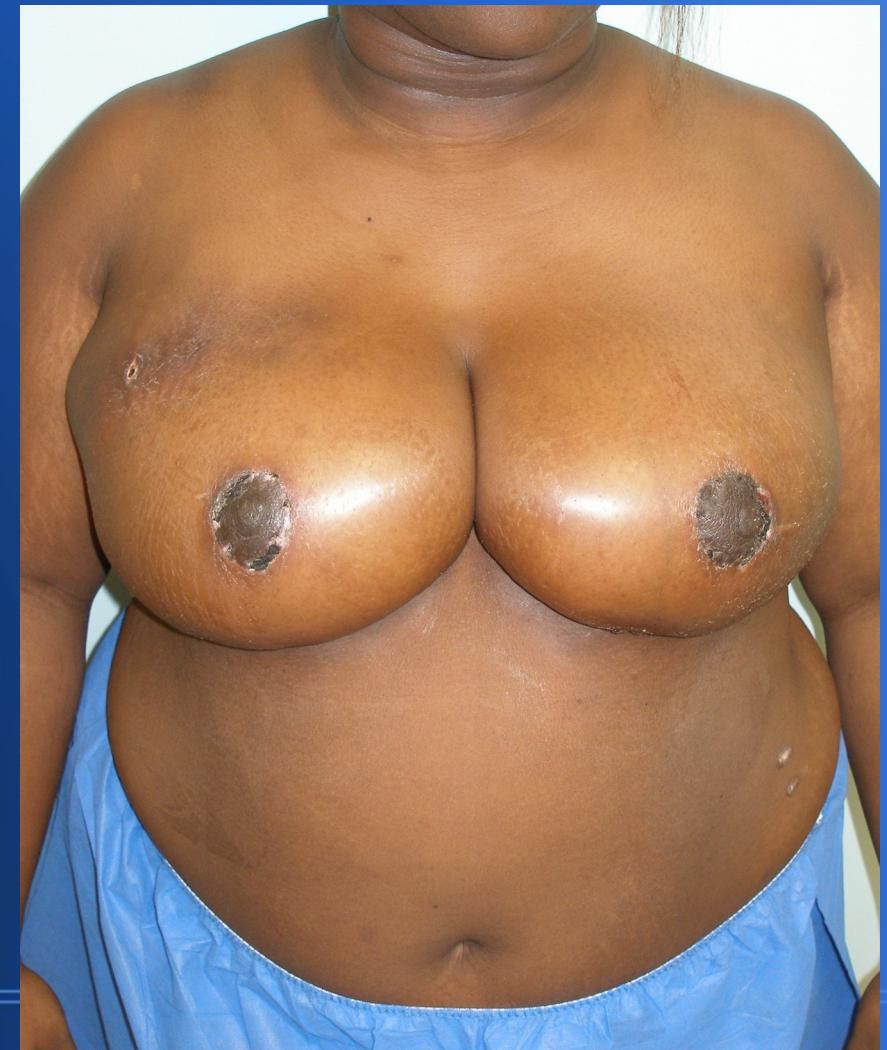

Example 6



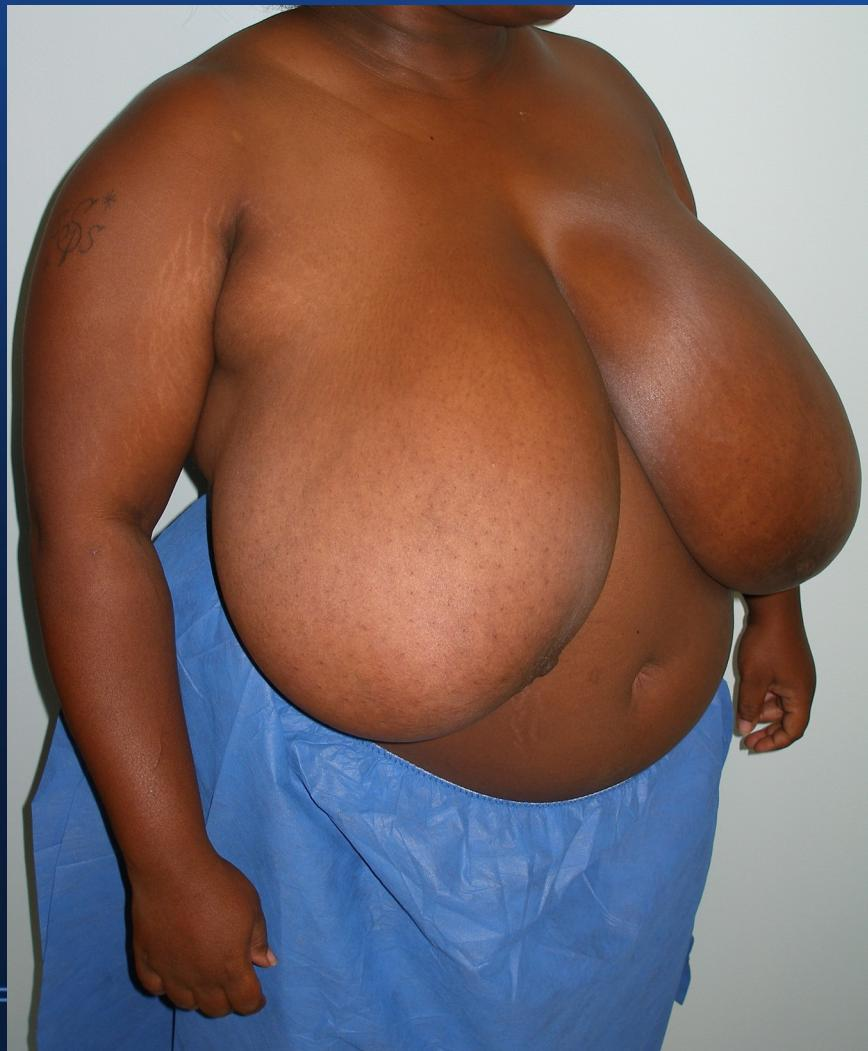

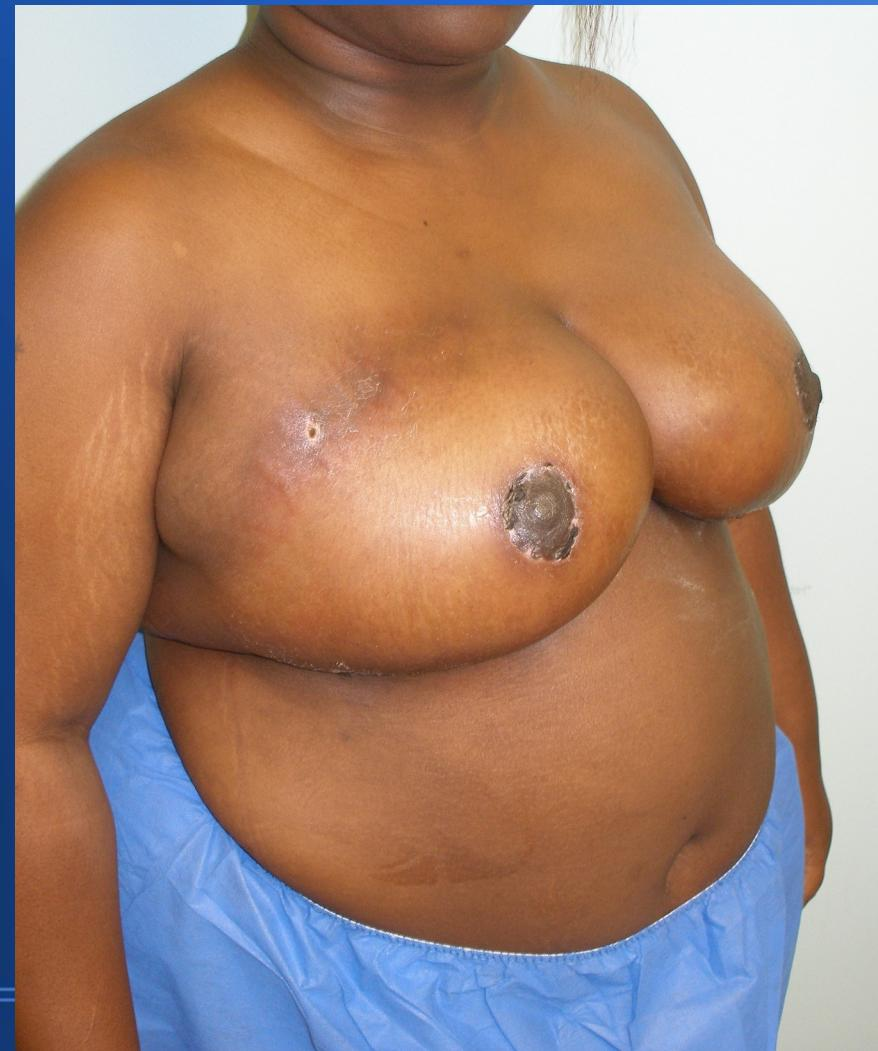

Example 6



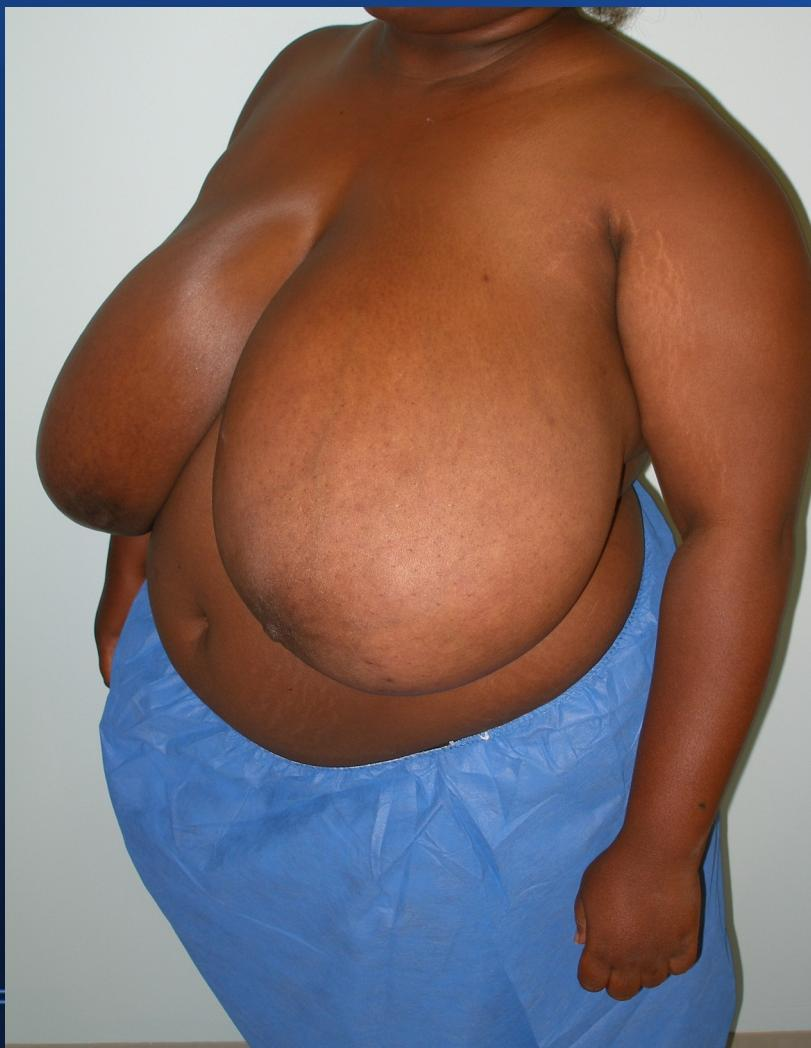

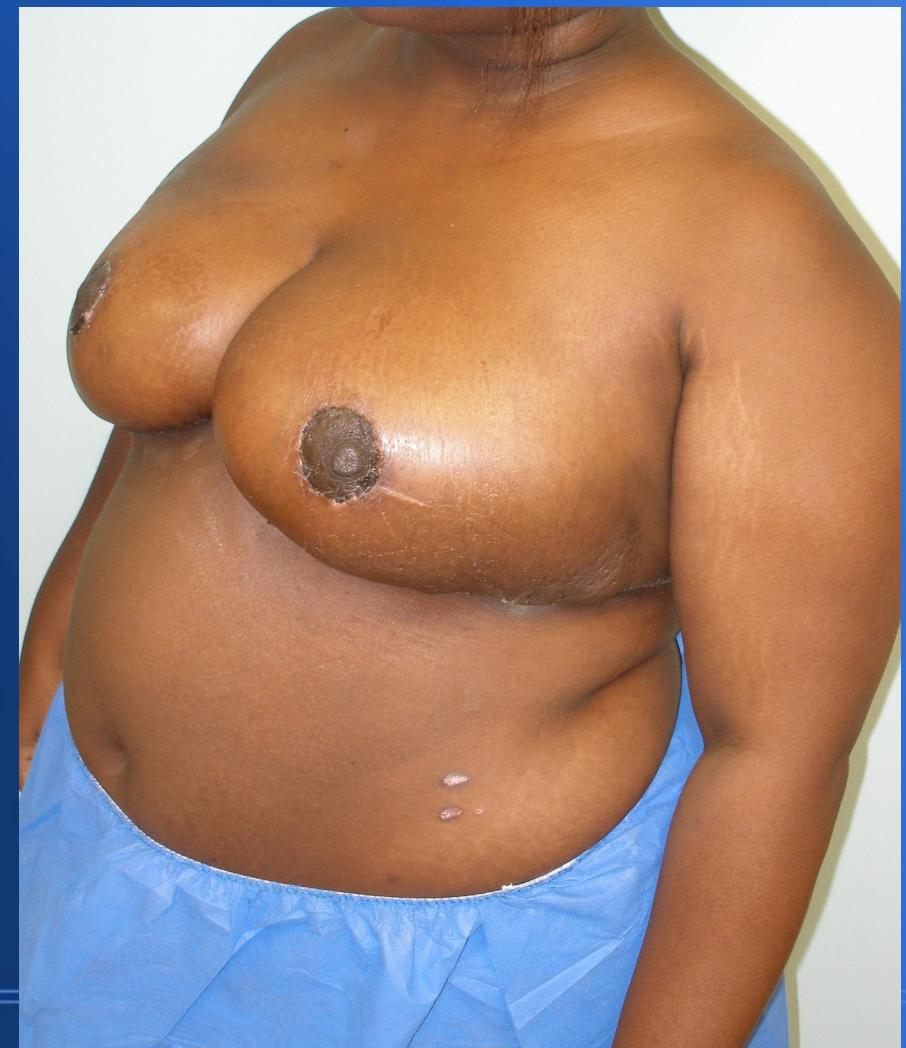

Example 7



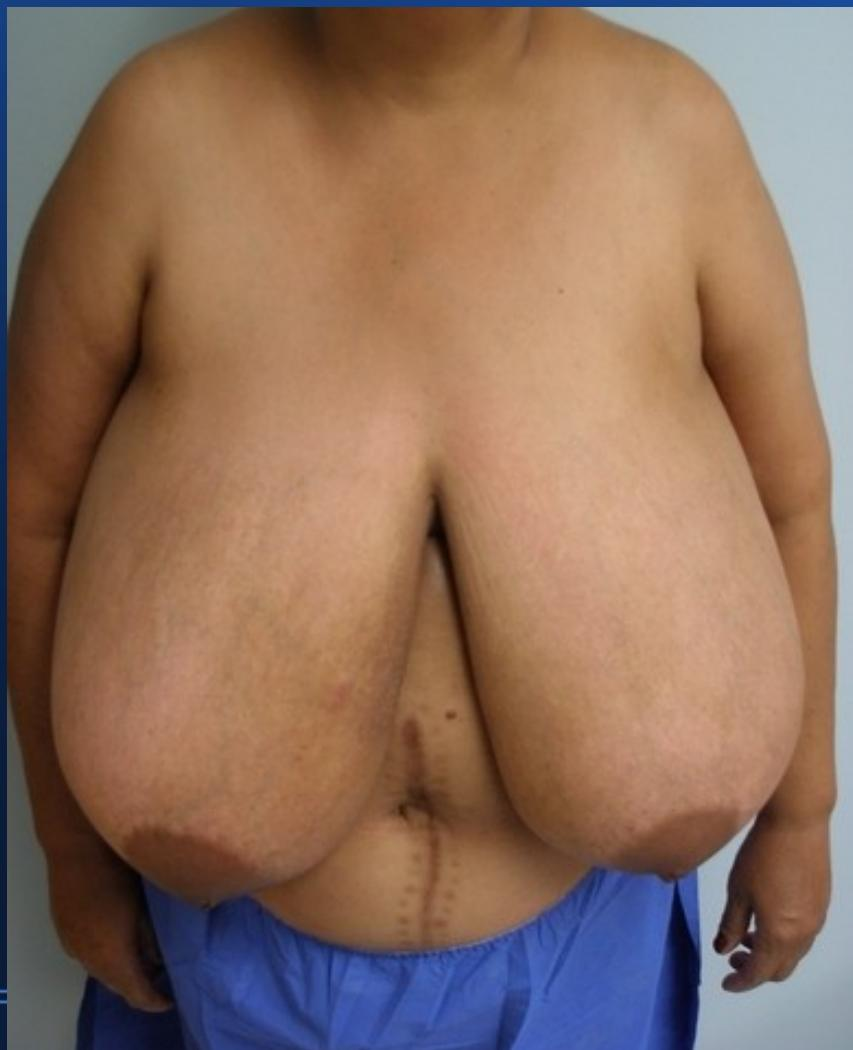

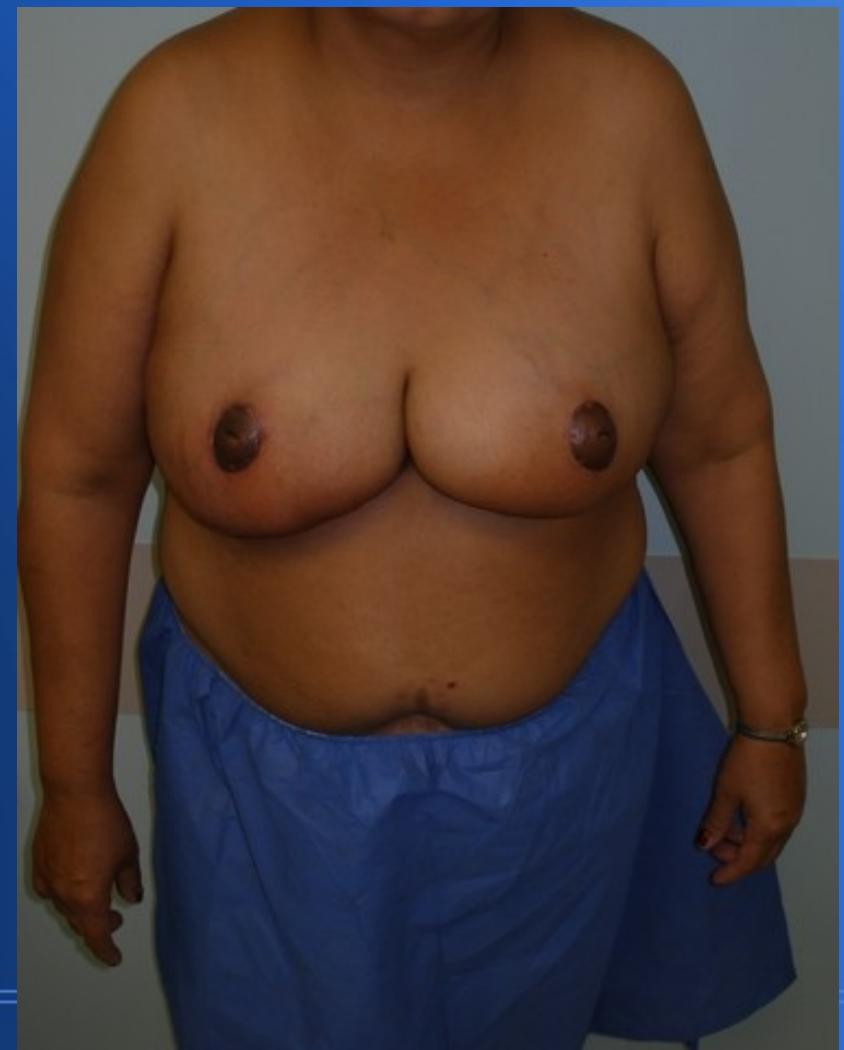

Example 7



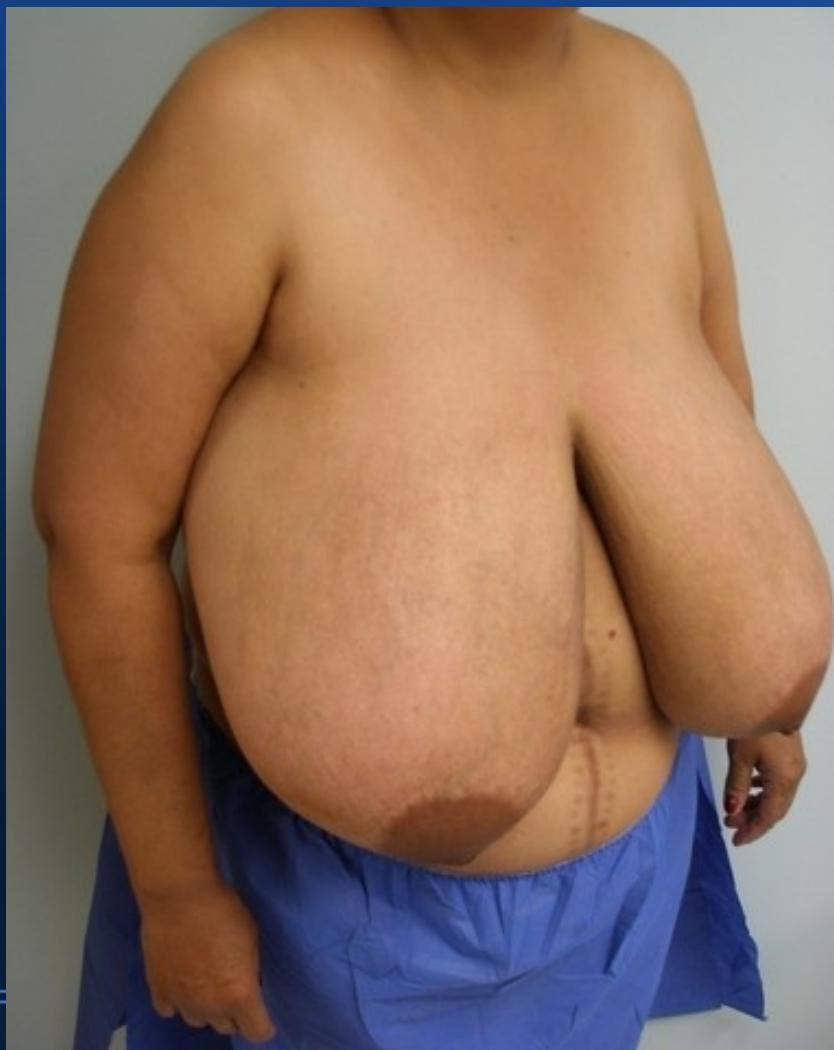

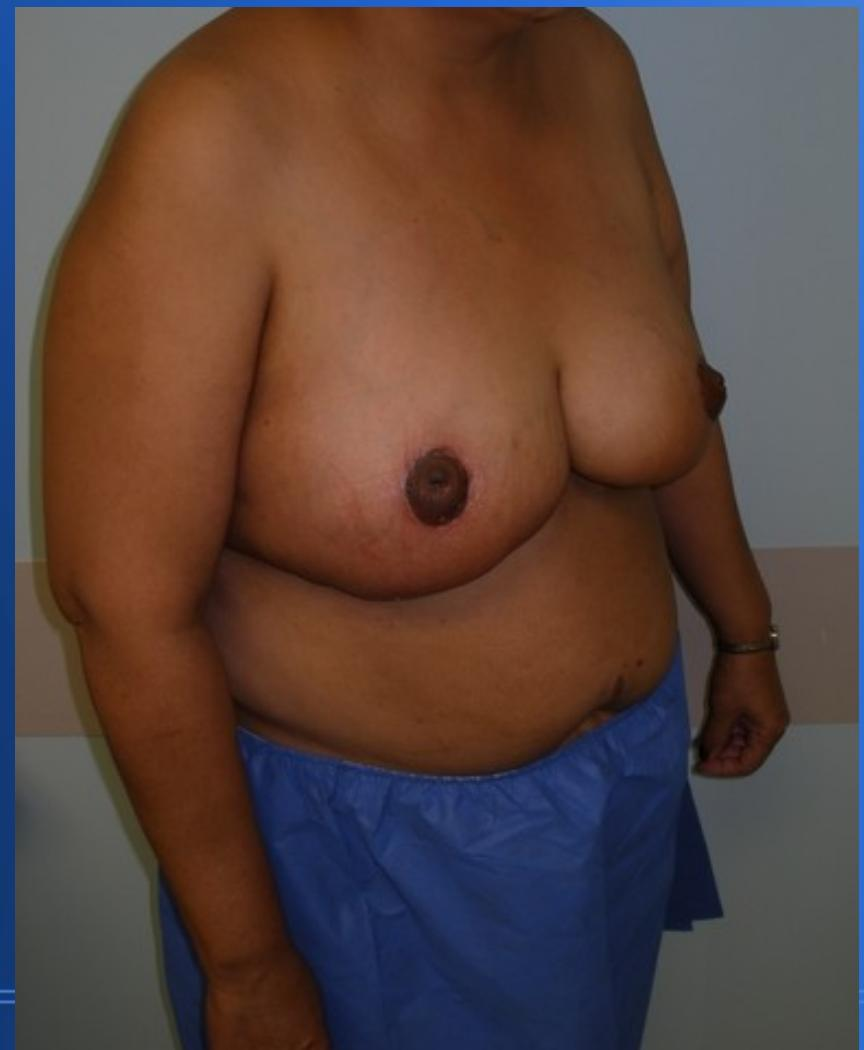

Example 7

